Comparison Of Two Different Osteosynthesis Technique To Evaluate Skeletal Stability In Advancement Genioplasty: A Retrospective Study

Dr. Manoj Kumar Rawat¹, Dr. Mohammed Ibrahim², Dr. Hemanadh Kolli³, Dr.Sriram Choudary Nuthalapati⁴, Dr Shilpa Sunil Khanna⁵, Dr. Gowri Swaminatham Pendyala⁶, Dr. Rahul VC Tiwari⁷

¹Assistant Professor, Dept. of Dentistry, Pt. Jawaharlal Nehru Government Medical College Chamba, Himachal Pradesh (Corresponding author);

²Assistant Professor, Department of Oral and Maxillofacial Surgery, College of dentistry, King Khalid University, Abha, Kingdom of Saudi Arabia;

³BDS, MPH, Northern Illinois University, DeKalb, Illinois, USA;

⁴Senior Lecturer, Dept Of Oral & Maxillofacial Surgery, Dhanalakshmi Srinivasan Dental

College & Hospital, Siruvachur, Chennai - Trichy national highway, Perambalur, Tamilnadu;

⁵M.D.S, Department of Oral and Maxillofacial Surgery, Senior Lecturer, Sri Ramakrishna Dental College and Hospital, Coimbatore, Tamil Nadu;

⁶Reader, Department Of Periodontics, Rural Dental College, Pravara Institute Of Medical Sciences, Loni, Ahmednagar, Maharashtra;

⁷OMFS, FOGS, PhD Scholar, Dept of OMFS, Narsinbhai Patel Dental College and Hospital, Sankalchand Patel University, Visnagar, Gujarat

ABSTRACT

Aim: To evaluate the skeletal stability in wiring and plating fixation technique after genioplasty advancement.

Methodology: Patients who came for repair of cleft alveolus were enrolled within the study. Retrospectively all the Lateral Cephalogram were taken for patients undergoing Orthognathic Surgery; pre-operatively, 1-week post-operative and 1-year post-operatively after advancement genioplasty. Two groups were divided in keeping with the osteosynthesis technique used, Group 1- Wiring Osteosynthesis (n=38) and Group 2- Miniplate Osteosynthesis (n=38). Linear measurements were done after tracing all the Lateral Cephalograms.

Results: In the semi rigid group (wire fixation) a mean horizontal advancement of 5.97 mm was in the midst of a relapse of 1.623 mm. The mean superior repositioning of menton was 0.7 mm. This was in the middle of a relapse of 0.3 mm during a period of 1 year. Within the rigid group (miniplate) a mean horizontal advancement of 4.815 mm was in the course of a relapse of 0.2 mm. The mean superior repositioning of menton was 0.975 mm.

Conclusion: The results of our study and our clinical experience indicate that this single plate is a particularly simple and extremely useful method of stabilization.

Keywords: Genioplasty, Orthognathic surgery, osteosynthesis

1. INTRODUCTION

Genioplasty is an orthognathic surgery designed to reshape or change the scale of the chin that involves both bony and soft tissue components. The advanced genial segment has customarily been steadied with wire osteosynthesis. Studies have shown that this method affords good stability.¹⁻³ Kirschner wires and Steinman pins have also been used and are thought to provide good stability.⁴ Bone plate osteosynthesis and screw fixation are other stabilization methods now widely used. all told cases, the chin should be rigidly fixed by either wires, miniplates or screws.⁵ a priority has been post-operative relapse, resorption, and remodelling. Initially, wiring procedures were wont to stabilize the osteotomized segments. Rigid fixation techniques were introduced in an effort to decrease the post-surgical relapse rate.^{6,7} Advancement genioplasty, compared with alloplastic implantation, can provide both functional and aesthetic benefits for the patient.⁸⁻¹³ Yet, despite numerous modifications and progress in advancement genioplasty, ¹⁴⁻¹⁸ facial plastic and plastic surgeons, unlike oral maxillofacial surgeons, seldom use this system.^{19,20} Much of this literature about advancement genioplasty is found in oral surgery journals. it's likely that facial plastic surgeons' comfort and familiarity with alloplastic implants contributes to their more widespread use of those implants than of advancement genioplasty. Although an alloplastic chin implant is faster and easier to perform than an advancement genioplasty, it does result later in complications, including infection, chronic inflammation, extrusion, bone resorption, capsular contraction, displacement, and chin ptosis. Some have reported that advancement genioplasty allows for the rectification of more byzantine deformities, offers greater patient satisfaction, allows heightened predictability, and provides superior stability than alloplastic implantation.²¹ In this study patients who have undergone direct osseous genioplasty together with other orthognathic procedures were selected to match the skeletal stability with rigid and semirigid fixation for advancement genioplasty by comparing the vertical and horizontal measurements on cephalometric radiographs followed-up to minimum 1 year.

2. AIM OF THE STUDY

To evaluate the skeletal stability in wiring and plating fixation technique after genioplasty advancement.

3. METHODOLOGY

Patients who came for repair of cleft alveolus within the department of oral and maxillofacial surgery of JMMCH & RI, Thrissur were enrolled within the study. Retrospectively all the Lateral Cephalogram were taken for patients undergoing Orthognathic Surgery; preoperatively, 1-week post-operative and 1-year post-operatively after advancement genioplasty from the year January 2012 to January 2017 in our institution. Two groups were divided in keeping with the osteosynthesis technique used, Group 1- Wiring Osteosynthesis (n=38) and Group 2- Miniplate Osteosynthesis (n=38). Linear measurements were done after tracing all the Lateral Cephalograms (Figure 1). Data were tabulated and statistical analysis was done. Consent (in English and native language) was also obtained from the subjects after explaining the procedure to them. If our hypothesis is proven, that wiring osteosynthesis is enough to supply skeletal stability for the advancement genioplasty then plating system won't be required which can reduce the price of armamentarium, time duration of surgery, post-operative infection and second surgery to get rid of the hardware. The measurements analysed were as follows:

- 1. Horizontal position of the hard tissue chin (P-PG)—the distance from point P to PG parallel to OPL.
- 2. Vertical position of inferior aspect of the hard tissue (OPL-MEPL)—the perpendicular distance from the OPL to MEPL.³

The statistical analysis was applied using SPSS 25.0 and employing Descriptive statistics and Student's t-test for assessing the comparison between variables.

4. RESULTS:

In the semirigid group (wire fixation) a mean horizontal advancement of 5.97 mm was in the midst of a relapse of 1.623 mm. The mean superior repositioning of menton was 0.7 mm. This was in the middle of a relapse of 0.3 mm during a period of 1 year. Within the rigid group (miniplate) a mean horizontal advancement of 4.815 mm was in the course of a relapse of 0.2 mm. The mean superior repositioning of menton was 0.975 mm. This was in the middle of a relapse of 0.1 mm during a period of 1 year. The 2 groups differed significantly (P = 0.008505144) in percentage horizontal change. The 2 groups failed to differ significantly within the percentage vertical change (P = 0.102416382). From the above data it is analysed that rigid fixation was more stable compared to non-rigid fixation.

Table 1- Pre- and postoperative horizontal and vertical measurements and ratio of relapse in
the two planes (mean+SD)

the two planes (mean±SD)											
	HORIZONTAL				VERTICAL						
	P-PG	P-PG1	P-PG2	Ratio	OPL-	OPL-	OPL-	Ratio			
					MEPL	MEPL1	MEPL2				
MINIPLATE	13.6mm	19.9mm	19.6mm	98.5	43.7mm	41.8mm	42.4mm	101.6			
	(2.2)	(2.4)	(2.5)	(4.2)	(4.4)	(4.2)	(4.1)	(2.5)			
WIRING	13.6mm	19.3mm	18.8mm	97.5	44.3mm	42.9mm	42.9mm	100.1			
	(2.1)	(2.5)	(2.6)	(5.4)	(3.4)	(3.1)	(3.2)	(2.2)			

* OPL = Occlusal Plane; MEPL = Menton horizontal plane; P = Posterior Reference Point, and PG = Pogonion. H = Horizontal and V = Vertical.¹

Table 2- Advancement and resorption in Horizontal and Vertical Component.

	MINIP	LATE	WIRING		
	HORIZONTAL	VERTICAL	HORIZONTAL	VERTICAL	
T2-T1	4.81 mm	0.7 mm	5.97 mm	0.9 mm	
T1-T3	3.67mm	0.4mm	2.37mm	0.3mm	
T2-T3	0.2 mm	0.3 mm	1.6 mm	0.1 mm	
P value for	0.102416382				
vertical					
changes					
P value for	0.008505144				
horizontal					
changes					

* T1- Preoperative measurements, P-PG; OPL-MePL, T2- Immediate post-operative, P-PG1; OPL1-MePL1, T3- One Year post-operative, P-PG2; OPL-MePL2, T2 to T1- Immediate surgical changes of hard tissues, T3 to T1- Follow up post-operative changes of hard tissues, T2 to T3- Relapse or resorption of hard tissues.¹

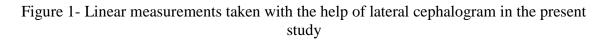

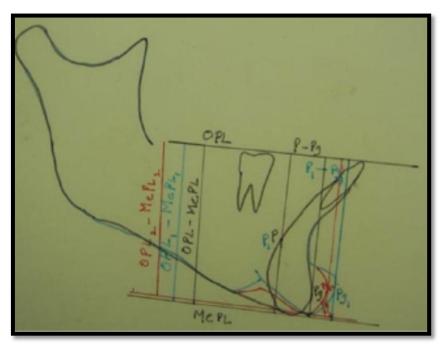

OPL = Occlusal Plane; MEPL = Menton horizontal plane; P = Posterior Reference Point, and PG = Pogonion. H = Horizontal and V = Vertical

5. DISCUSSION:

The knowledge of facial changes produced by orthognathic surgery and also the long-term stability of results allows the surgeon to style a particular treatment plan accurately for his patient with predictable results. This also enables the orthodontist and surgeon to create accurate prognostic tracings of the intended operation in order that the patient may more readily understand the proposed procedure and also provide a concept of the facial changes to be anticipated.²² The main purpose of this study was to judge and compare the steadiness of advanced genial segment when one bone plate is employed for fixation versus wire osteosynthesis by means of cephalometric analysis. the quantity of horizontal skeletal changes occurring at the pogonion and point P, the quantity of vertical skeletal changes occurring at menton with relation to occlusion plane on preoperative and post-operative cephalometric radiographs after advancement genioplasty was assessed. Bone fragment fixation methods, mainly involve chrome steel wires or a miniplate. Both methods of fixation are effective, although the miniplate method is more reliable, easy to use, and has been used more widely. Today, controversy remains between the 2 methods with each technique citing simple use, predictability, low morbidity, and excellence of results.²³ Like any other maxillofacial osteotomy, osteotomy of the inferior border of the mandible are often adversely stricken by two completely different mechanisms firstly the skeletal instability, where the advanced genial segment changes in position before osseous union, there by rapidly altering the surgical end result. The second being osseous remodelling, where the advanced genial segment is slowly recontoured during the remodelling process, by which the ultimate result may differ from the immediate post-surgical outcome. The pattern of bone remodelling that happens within the chin after advancement osteotomy of inferior border of the mandible is now a really well-known phenomenon. The vascular supply to the osseous genioplasty pedicle has been proposed to be a very important predictor of the relapse and resorption.²⁴

Qualitative evaluation of bone remodelling showed that there have been areas of bone deposition and resorption occurring simultaneously within the genioplasty sites. Extensive bone deposition was observed along the anterior portion of the proximal segment, around and immediately above osteotomy site at the point B area. Another area of bone deposition was along the posterior edges of the distal segments bilaterally, where the proximal and distal segments interfaced, resulting in the rounding of the sharp edges resulting from the osteotomy, altogether cases where a spot was present between the 2 segments of bone, new bone formation bridged this gap completely. But this remodelling pattern failed to affect the horizontal stability of PG. Henceforth the fixation devices for genioplasty should be placed on the parts of bone deposition.²⁵ During this study, plates used for fixation were placed in bone deposition areas. Palpation of the region intraorally and extra-orally failed to show any evidence of the hardware. None of the patients had pain or discomfort with and without palpation of the region. The usage of rigid fixation has some technical advantages with large advancements or when the chin is transposed three dimensionally. Screw osteosynthesis is a smaller amount time consuming and will afford more accurate positioning of the transsected segment. Wire osteosynthesis is, however, less costly. Our study showed a post-operative resorption which is extremely less. Large advancements aren't possible with wire fixation technique. The full amount of advancement possible with wire fixation is that the total thickness of the cortex of the genium. Any advancement beyond this can be impracticable with wire fixation technique. The quantity of advancement can't be predicted. Wire fixation technique isn't as simple as plate fixation. Plate becomes palpable in patients in less soft tissue, where wire fixation is of prime importance.

6. CONCLUSION

The results of our study and our clinical experience indicate that this single plate is a particularly simple and extremely useful method of stabilization. Although there are minor discrepancies with regard to vertical and horizontal components much resorption and remodelling was observed just in case of wire fixation at bone resorption areas than at PG. The plate provides considerable advantages over other methods of fixation.

Acknowledgement:

We thank Dr. Rafia Jabeen, BDS, AME'S dental college Raichur, Karnataka, India for assisting in literature collection and reviewing the manuscript.

REFERENCES

- [1]. Reyneke JP, Johnston T, Vander Linden WJ (1997) Screw osteosynthesis compared with wire osteosynthesis in advancement genioplasty: retrospective study of skeletal stability. Br J Oral Maxillofac Surg 35:352–356
- [2]. Park HS, Edward Ellis III, Fonseca RJ, Reynolds ST, Mayo KH (1989) A retrospective study of advancement genioplasty. Oral Surg Oral Med Oral Pathol 67:481–489
- [3]. Mahaboob Shaik, N. Koteswar Rao, N. Kiran Kumar, G. Prasanthi. Comparison of Rigid and Semirigid Fixation for Advancement Genioplasty.J Maxillofac Oral Surg. 2013 Sep; 12(3): 260–265.
- [4]. Kirkpatrick TB, Woods MG (1987) Skeletal stability following mandibular advancement and rigid fixation. J Oral Maxillofac Surg 45:572–576
- [5]. DeFreitas CL, Ellis E, Sinn DP (1992) A retrospective study of advancement genioplasty using a special bone plate. J Oral Maxillofac Surg 50:340–346
- [6]. Yamin Tarakji., et al. "The Use of Resorbable Plate or Lag Screw in Fixation After Genioplasty a Comparative Study". EC Dental Science 16.5 (2017): 207-235.

- [7]. David Chan, Yadranko Ducic. A Simplified, Reliable Approach for Advancement Genioplasty. JAMA Facial Plast Surg. 2016;18(2):114-118.
- [8]. Alvarez CM, LessinME, Gross PD. Mandibular advancement combined with horizontal advancement genioplasty for the treatment of obstructive sleep apnea in an edentulous patient: a case report. Oral Surg Oral Med Oral Pathol. 1987; 64(4):402-406.
- [9]. Bertossi D, Albanese M, TurraM, Favero V, Nocini P, Lucchese A. Combined rhinoplasty and genioplasty: long-term follow-up. JAMA Facial Plast Surg. 2013;15(3):192-197.
- [10]. Chang EW, Lam SM, KarenM, Donlevy JL. Sliding genioplasty for correction of chin abnormalities. Arch Facial Plast Surg. 2001;3(1):8-15.
- [11]. Islam S, Uwadiae N, Ormiston IW. Orthognathic surgery in the management of obstructive sleep apnoea: experience from maxillofacial surgery unit in the United Kingdom. Br J Oral Maxillofac Surg. 2014;52(6):496-500.
- [12]. Jones BM, VeselyMJ. Osseous genioplasty in facial aesthetic surgery—a personal perspective reviewing 54 patients. J Plast Reconstr Aesthet Surg. 2006;59(11):1177-1187.
- [13]. Bruno Carlo B, Mauro P, Silvia B, Enrico S. Modified genioplasty and bimaxillary advancement for treating obstructive sleep apnea syndrome. J Oral Maxillofac Surg. 2008;66(9):1971-1974.
- [14]. Ousterhout DK. Sliding genioplasty, avoiding mental nerve injuries. J Craniofac Surg. 1996;7(4): 297-298.
- [15]. Reyneke JP, Sullivan SM. A simplified technique of genioplasty with simultaneous widening or narrowing of the chin. J Oral Maxillofac Surg. 2001; 59(10):1244-1245.
- [16]. ShaikM, Koteswar Rao N, Kiran Kumar N, Prasanthi G. Comparison of rigid and semirigid fixation for advancement genioplasty. J Maxillofac Oral Surg. 2013;12(3):260-265.
- [17]. Triaca A, Furrer T, Minoretti R. Chin shield osteotomy—a new genioplasty technique avoiding a deep mento-labial fold in order to increase the labial competence. Int J Oral Maxillofac Surg. 2009; 38(11):1201-1205.
- [18]. Wang J, Gui L, Xu Q, Cai J. The sagittal curving osteotomy: a modified technique for advancement genioplasty. J Plast Reconstr Aesthet Surg. 2007;60 (2):119-124.
- [19]. Fan K, Kawamoto HK, McCarthy JG, et al. Top five craniofacial techniques for training in plastic surgery residency. Plast Reconstr Surg. 2012;129(3): 477e-487e.
- [20]. Strauss RA, Abubaker AO. Genioplasty: a case for advancement osteotomy. J Oral Maxillofac Surg. 2000;58(7):783-787.
- [21]. Hamilton MM, Chan D. Adjunctive procedures to neck rejuvenation. Facial Plast Surg Clin North Am. 2014;22(2):231-242.
- [22]. Reyneke JP, Johnston T, van der Linden WJ. Screw osteosynthesis compared with wire osteosynthesis in advancement genioplasty: a retrospective study of skeletal stability. British journal of oral and maxillofacial surgery 1997;35:352-356.
- [23]. Bell WH, Gallagher DM (1983) The versatility of genioplasty using a broad pedicle. J Oral Maxillofac Surg 41:763–769.
- [24]. Storum KA, Bell WH, Nagura H (1988) Microangiographic and histologic evaluation of revascularization and healing after genioplasty by osteotomy of the inferior border of the mandible. J Oral Maxillofac Surg 46:210–216.
- [25]. DeFreitas CL, Ellis E, Sinn DP. A retrospective study of advancement genioplasty using a special bone plate. J Oral Maxillofac Surg 1992;50:340–346.