ISSN 2515-8260

Volume 07, Issue 06, 2020

# Review on Lipoma and Case Studies

Ashutosh Niranjan, Jagdish Mutreja

School of Medical Sciences & Research,

Sharda University, Greater Noida, Uttar Pradesh

Email Id- ashutosh.niranjan@sharda.ac.in, jagdish.mutreja@sharda.ac.in

ABSTRACT: Lipomas are one of the commonest mesenchymal tumors in grown-ups which is moderate developing benevolent delicate tissue tumors. Albeit most lipomas are < 5cm in size, goliath lipomas >10cm have likewise been accounted for in various pieces of the body that infrequently happen in head and neck locale. Invading lipoma is an extraordinary mesenchymal neoplasm when a patient presents with an enormous, quickly advancing penetrating lipoma of the head and neck district, the chance of threat ought to be kept in mind. Lipomas are kind mesenchymal neoplasms of delicate tissue that can be found in any piece of the human body. Then again, their presence in the oral mucosa is somewhat phenomenal, with approximately 4% of the cases happening in the oral pit. The aim of this paper is to introduce the significance of finding and treatment of intraoral lipoma. Clinicians must be capable to recognize uncommon injuries, as intraoral lipomas, to provide appropriate treatment, in this manner guaranteeing solace and quality of life for the patient.

KEYWORDS: Lipoma, Mesenchymal Neoplasm, Infiltrating Lipoma, Diagnosis.

### **INTRODUCTION**

Lipoma is the most widely recognized kind delicate tissue mesenchymal neoplasm with a predominance pace of 2.3 per 1000 individuals. It happens for the most part in the fifth and 6th many years of life. Most frequent regions of lipomas are the arm, shoulder, back, legs, and face. Just 15% lipomas happen in the neck and head region. The most widely recognized area of lipoma on the head and neck locale is the cheek, trailed by the tongue, buccal mucosa, lip and neck. Typically it emerges in the back triangle which is infrequently observed parallel to cervical region. Infrequently these tumors arrive at tremendous size (more prominent than 12 cm) to call a mammoth lipoma[1], [2]. The oral cavity typically includes healthy mesenchymal fragile tissue Neoplasms. Lipoma is a type of tumor that arises in oral mucosa every now and then. About 20% of the lipomas are found in the local head and neck. In which just 1 to 4 percent are oral lipomas. In spite of the fact that the etiology of lipoma is obscure, possible causes which have been hypothesized are injury, infection, chronic disturbance, hormone alteration, metaphase of muscle cells, lipoblastic undeveloped cell home in origin. Lipoma appears to be progressively basic in large individuals. Lipomas present clinically as gradually expanding, smooth-surfaced soft yellowish development. Separating it from other mesenchymal tumors is obligatory as it plays a significant role in treatment plan and analysis. This article presents a case of an intraoral lipoma in an uncommon area.

Paget described a lipoma entered the muscle of the trapezius in 1853, and the term lipoma invaded by Regan et al. was given in 1946. Greenberg et al. subsequently perceived that penetrating lipoma could be intermuscular or intramuscular, based on Moriconi's characterisation, separating lipomas depending on whether they are located between or inside muscles. Consequently, intramuscular lipomas is often considered to pose an infiltrative variant that is characterized / non-infiltrative and combined (with invasion zones and all areas characterised). It should be remembered that a large amount of the intermuscular and few

ISSN 2515-8260 Volume 07, Issue 06, 2020 intramuscular lipoms grow and closed in the area of specific structures rather than penetration [3]. Getting a big lipoma from a little muscle with an enormous additional muscular section or intermuscular lipoma, which preferably penetrated the corresponding muscle, is difficult to describe here and there. Since many hospitals are not informed yet of the extraordinary lipoma inside the body, knowledge about this condition will help a doctor take care of the patient and lead them on, to make them nervous to fearful of risks. The article discusses the characteristics of intramuscular lipoma in epidemiological, neurotic, psychiatric and illustration as well as describing their diagnosis and recovery outcomes after care.

# **EPIDIMEOLOGY**

There is no clear epidemiological or segmental feature of intramuscular lipoms. The way intramuscular lipoms are moderately unusual, have been researched and categorized in a similar range as other deep, shallow lipoms, added to the problems in better distinguishing the epidemiological and segmental specific characteristics for these tumors[2]. Another mitigating aspect is that a significant number of old procedures for lipomatous tumors require cytogenetic examination, and may misdiagnose intramuscular liposarcoma in low conditions that are alone histologically reliant, thereby providing more details inappropriately in these investigations.

# Pervasiveness

Intra-muscular lipoma is somewhat uncommon, as it shows that over 1.8% of all essential fatty tissue tumors are equal and under 1% all are equal. Furthermore, Fletcher et al . found that 83% were infiltrative and 17% characterized very highly. For 5-15 percent of cases, lipomas are determined to be distinct. Nevertheless, most intramuscular lipomas occur inside a single (singular) muscle, with at least two muscles identified in just a few cases. Intramuscular lipoma association with a wide variety of various lipomatous and nonlipoma tumors have been identified in related patients once in a while, such as axtre cell lipoma, parosteal lipoma, very isolated liposarcoma and laryngeal squamous cell carcinoma.

# Age appropriation

Intramuscular lipomas can occur from age to maturity in all ages. In any event, the bulk of them are aged 40-70. The average age at the outset was 58,7 years, 54 years, 50 years, 49 and 48 years. Fletcher et al. found that the average age of infiltration was 51.5 years and the entire subtype was 47.25 years. for infiltration[4].

## Sex dispersion

There has actually been no explicit sex orientation. For several of the research in which intramuscular lipomas have been systematically tested, though, there is a preference among women. Fairly, other major studies have found that men are more consistently affected than women. Ramos-Pacua et al. for example, found that 62 per cent were men and 38 per cent were women out of 50 patients with intramuscular or intermuscular lipomas. In each case, the sexual orientation transmittance of various lipoma subtypes did not appear independently, which undeniably distorted the accuracy of this segment trademark.

## Anatomical dispersion

ISSN 2515-8260 Volume 07, Issue 06, 2020 While intramuscular lipomases appear primarily in the enormous muscles of the appendages and spine, it is generally recognized that they are present in nearly every anatomical location. Various inquiries have not determined the specific distribution of property. Nishida et al . pointed out that the thigh preceded by the shoulder was the most commonly recognised location. Basset et al . observed that the upper appendage or chest wall contained 47 per cent of intramuscular lipomas. Fletcher et al . also found that 39%, 21% in the head and neck, 19% in the top appendage and 11% in the lower appendages of the infiltration subtype were located in the storage area. Of example, 87.7 percent of the all-round forms is found in the stock space and 12.7 percent in the brain. The tongue was one of the most frequently used positions in the head and neck areas, where different muscles collaborated, such as the neck muscles, lips, jaw and tendon of the orbicular and temporal muscles. Hand and foot intramuscular lipoms are rare.

# INFILTRATING LIPOMA

Penetrating lipoma is an uncommon variation of lipoma originally characterized by Regan in 1946. At the point when the lipoma attack muscles or vessels the which is called invading lipoma. These tumors are not exemplified, widely including the vessels, muscle, nerve, or profound delicate tissues. The commonplace infiltrative development example of penetrating lipoma can cause a misdiagnosis of danger[5]. There are two sorts invading lipomatous, lipoma and angiolipoma. Angiolipoma is portrayed by vascular parts; in any case invading lipoma is described by develop fat cells. CT and MRI are significant for finding of penetrating lipoma. Particularly MRI gives data about connection between tumor-encompassing tissues.

# IMAGING

Symptomatic imaging can be useful to evaluate these sores. CT and MR imaging signal power attributes of lipomas are like subcutaneous fat. On CT filters, lipomas watch like homogeneous hypo weakened injuries. Hounsfield unit estimations of lipomas are between - 66 and - 125. They as a rule don't show differentiate improvement. Lipomas have run of the mill signal force on MR pictures. On T1-weighted pictures, lipomas are seen high sign power, then again on T2-weighted pictures; these injuries have low sign force. Both of pictures can be useful about mass area and relationship encompassing delicate tissue.

## Roentgenographic imaging qualities

The plain radiographs will either be unremarkable or have a fragile radiocarbon tissue mass of fat darkness. Most situations are pointed and the envelope sash can be differentiated from time to time as a thin sheet with a higher thickness. Within the tumor region, relatively vague muscle lines can be seen. Often the packages will govern to the point of misinterpretation of the true meaning of a wickedness. Delicate calcifications in tissue may be observed once in a while[6], [7]. Angiography is typically not apparent with increased vascularity, abnormal growth of the arteries and early venous filling. If masses are found in the bosom region, in which mammography is performed, the pectoral muscle can be seen to have radiolucent mass of fat.

# Ultrasonographic imaging attributes

Ultrasound has played an significant part in lipomatous tumor research. Conversely, occasional studies have reported or recorded ultrasound highlights for intramuscular lipomas. We have

ISSN 2515-8260 Volume 07, Issue 06, 2020 provided a number of ultrasound products, including shallow lipomas. There is no significant review of intramuscular lipomas' ultrasound attributes. Nevertheless, the ultrasound highlights of 64 deep-set lipoma were examined by Paunipager et al.: most of them intramuscular. ,They found that the shape shifted and became ovoid, roundish, geological and oblong during their study. While many lipoms had very marked edges, a limited amount had badly defined edges. Ultrasound was hyperogeneous in most situations, but in a limited division of the sample it was hypoechoic and isoechoic in the same way. In comparison with local muscle, acoustic communication was usually increased and often perceived to be equal and decreased [8]. Much of the lipomas provided fine inner echos which matched the long tumor hub. Many lipomas had no internal ultrasound vascularity, although some of them reported mild to marginal vascularity. Tumors with intertwined muscle filaments can appear heterogeneous and will be weakened by ultrasound imagery. Zamora et al . revealed an indication of intermittent and inter digital infiltrative intramuscular lipoma that made the mill look streaky.

# Histopathologic Features

Perceptibly, lipomas are normally delicate, all around encircled masses including a yellow cut surface. They generally have a slight container. Lipomas are made out of lobules of uniform, develop fat tissue. Lipomas are diffusely positive for S-100 protein however this isn't explicit for lipomas. Great benevolent lipomas frequently show chromosomal modifications of 12q14-15, 6p and 13q.9. For these injuries, greatest test is separating a lipoma from an all-around separated liposarcoma. The nonappearance of vacuoles in the sporadically molded cores and expanded size of the phones might be useful for finding of a well differentiated liposarcoma.

# CASE STUDY

A 55-year-old male suffered from lipoma in the oral cavity. On assessment of the patient, a development was noted in the privilege retro molar territory. History uncovered that the growth began 10 years back. It was at first little and has grown to the current size. Occassionally, the patient whined of discomfort while eating. Assessment of the injury uncovered a  $1 \times 1$  cm well circumscribed, pedunculated, smooth surfaced notetender development in the right retro molar zone which was in nearness to the posterior third of the tongue (Figure 1). The shade of the development was of lipoma is totally autonomous of typical body fat. In not many instances of lipoma, adjustment of 12q, 13q, 6pchromosomes have been observed. The acknowledged order of kind lipomas includes the categorics: Classic lipoma; lipoma variations, e.g. angiolipoma, chondroid lipoma, myolipoma, axle cell lipoma, hamartomatous sores; diffuse lipomatous proliferation and hibernoma. Lipomas can happen in various anatomic destinations, including major salivary organs and various parts of the mouth. The most widely recognized site of oral lipomas is the buccal mucosa, a locale wealthy in greasy tissue, followed by the tongue, lips, floor of the mouth, sense of taste and gingival. This design compares to the amount of fat stores in the oral cavity[8]. Most patients with lipoma are above 40 years old or more seasoned, lipomas are phenomenal in children. Clinically, oral lipomas by and large present as mobile, painless, submucosal knobs, with a yellowish color. They may be pedunculated or sessile. The consistency of the lesion fluctuates from delicate to firm, contingent upon the quality and circulation of stringy tissue and profundity of the tumor. The event of numerous lipomas is related with Cowden's disorder or various hamartoma syndromes.

eneralized lipomatosis has been accounted for to contribute to unilateral facial extension in hemifacial hypertrophy. Lipomas have the important differential analysis of fibromas, which is

ISSN 2515-8260 Volume 07, Issue 06, 2020 made out of sinewy tissue and much more firm. In perspective on their comparable clinical highlights, other tumors, for example, thyro glossal channel pimples, ectopic thyroid tissue, pleomorphic adenoma, muco-epidermoid carcinoma, and oral dermoid and lympho-epithelial growths ought to also be remembered for the differential diagnosis. The clinical presentation of oral lymphoepitheles is somewhat similar to oral lipomas which typically takes place in 33% of life and is focused on the lips, sensitive palate and mucus of the oral lipomas, a position unusual for oral lipomas. Oral dermoids and epidermoid blisters, which are also found in the midline of the mouth as submucosal knobs. When oral lipoma may also appear as a deep knob of ordinary nature, it should also be recalled for differential treatment for coloring, saliva glands tumors and benign mesenchymal neoplasms. For traditional radiographs, lipoms can display changes. Seldin et al. have just reported comparative highlights in occlusal radiographs. Shaped tomography, ultrasound and MRI are effective instruments in the majority of cases in this regard. When the surrounding fibrovascular tissues are transiluminated, the lipoid features are less complex and more regular. In the assumption that CT and ultrasound tests are less effective, X-ray examinations are very useful.

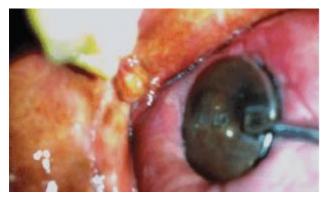

Figure 1: A Notetender Mass DIFFERENTIAL DIAGNOSIS

Lipoma should be recognized from epidermal growths, liposarcomas, nodular fascitis, metastatic sickness, nodular subcutaneous fat rot, erythema nodosum, subcutaneous tumors, vasculitic knobs, sarcoidosis, rheumatic knobs, hematomas and contaminations. In extra, goliath intramuscular lipomas ought to be separated from liposarcomas, metastatic carcinomas and dangerous histocytomas.

# TREATMENT

Intramuscular lipomas are treated according to the location, scale, and clinical circumstances of the tumor, depending upon the sore. Treatment of symptomatic intramuscular lipoms has a limited workload in preservation. When there are little lipoma and there is no helpful constraint, it is necessary to recognize the fundamental essence and to console them. In spite of the fact that there are a few reports of fruitful treatment of lipomas with intra lesional infusion of items, for example, steroid in creature considers, the job of that kind of treatment in people isn't obviously defined[9], [10]. Surgical retrieval is a judgment therapy when the patient is symptomatic and often correction. Negligible mining of the very nearby area and extensive free editing of infiltrative terrain would help to avoid recurrences at any conceivable point. Debulking is also a helpful option, whether it causes significant functional failure in an unsatisfactory environment

ISSN 2515-8260 Volume 07, Issue 06, 2020 for full extraction or complete resection. In addition, intramuscular lipoma care radiotherapy and chemotherapy is not recommended because of the nice nature of this tumor. Treatment choices are non-excisional and excisional strategies. Non-excisional systems are stereoid infusions, which brings about fat decay, and liposuction, which obliterates the fat tissue. The most widely recognized choice of treatment of lipomas is straightforward extraction. During extraction, Surgeon ought to make certain to expel the tumor with case to forestall repeat. After extraction neighborhood repeat rate is under 5%. The penetrated lipomas have higher repeat rate than little soliter lipomas.

### DISCUSSION

Lipomas are the most oftentimes experienced delicate tissue tumors. Lipomas may once in a while happen profoundly, developing between or intramuscularly, which may penetrate encompassing tissues (muscle, enormous vessels and so on.). Intramuscular lipoma happens most normally on the limits, however is uncommon in the head and neck territory. Flecther and Martin-Bates arranged intramuscular lipomas which were well circumscribed and infiltrative sorts, in 1988. Infiltrative sort once in a while happens in the head and neck area. A researcher revealed an invading lipoma case which was settled in the tongue. In like manner, Shirasuna et al and Takeda et al announced penetrating lipoma cases in tongue. A specialist revealed a case which settled lower lip and buccal mucosa; they additionally announced that the tumor invaded the jaw. Derin revealed an invading lipoma case, which settled in horizontal neck and penetrated the normal carotid supply route. These cases show us, penetrating lipomas may cause genuine clinical circumstance. And furthermore they could be misdiagnosed like a liposarcoma. Prior to arranging medical procedure, radiological test ought to be performed cautiously. The lipomatosis are made out of just fat tissue permits a certain conclusion for lipoma at MR or CT imaging, in light of the fact that well differentiated liposarcomas have heterogeneous appearance.

## CONCLUSION

Lipomas are viewed as a little tumor, once in a while which can become bigger and called monster lipoma. The entirety of lipomas, particularly goliath lipomas ought to be recognized from liposarcoma. After right conclusion, imaging ought to be performed for arranging of treatment. CT and MRI can be useful about area and highlights of the tumor. The best choice of treatment of mammoth lipoma is absolute extraction. If the tumor is totally evacuated, repeat chance will be low. Particularly in penetrating lipomas, treatment of lipomas ought to be arranged cautiously. It will permit staying away from difficulties and recurrence. Clinicians must have the option to perceive uncommon sores like intraoral lipomas to give suitable treatment, thereby ensuring solace and personal satisfaction for the patients. Additionally the clinicians must have the option to perceive uncommon sores like intraoral lipomas to give proper treatment, thereby ensuring solace and personal satisfaction for the patients.

#### REFERENCES

- [1] A. Accogli *et al.*, "Spinal lipoma as a dysembryogenetic anomaly: Four unusual cases of ectopic iliac rib within the spinal lipoma," *Birth Defects Res. Part A Clin. Mol. Teratol.*, 2016, doi: 10.1002/bdra.23489.
- B. Tao *et al.*, "Copy number variants analysis in whole-genome of patients with lipoma tethered cord syndrome," *Natl. Med. J. China*, 2017, doi: 10.3760/cma.j.issn.0376-2491.2017.01.004.
- [3] K. E. Scott, G. Frydman, J. G. Fox, and V. Bakthavatchalu, "Spontaneous urinary bladder leiomyoma in a rhesus

ISSN 2515-8260 Volume 07, Issue 06, 2020

macaque (Macaca mulatta)," Comp. Med., 2018, doi: 10.30802/AALAS-CM-17-000050.

- [4] J. J. Rowe, A. L. Cheah, and B. C. Calhoun, "Lipomatous tumors of the breast: A contemporary review," Seminars in Diagnostic Pathology. 2017, doi: 10.1053/j.semdp.2017.05.008.
- [5] K. Clesham, J. G. Galbraith, A. Ramasamy, and A. Karkuri, "Giant lipoma of the hand causing median nerve compression," *BMJ Case Rep.*, 2017, doi: 10.1136/bcr-2017-220056.
- [6] B. C. Dickson, N. D. Riddle, J. S. Brooks, T. L. Pasha, and P. J. Zhang, "Sirtuin 1 (SIRT1): A potential immunohistochemical marker and therapeutic target in soft tissue neoplasms with myoid differentiation," *Hum. Pathol.*, 2013, doi: 10.1016/j.humpath.2012.10.001.
- [7] S. Suarez and J. D. Hernandez, "Laparoscopic repair of a lumbar hernia: Report of a case and extensive review of the literature," *Surg. Endosc.*, 2013, doi: 10.1007/s00464-013-2884-9.
- [8] D. Creytens *et al.*, "Atypical Pleomorphic Lipomatous Tumor: A Clinicopathologic, Immunohistochemical and Molecular Study of 21 Cases, Emphasizing its Relationship to Atypical Spindle Cell Lipomatous Tumor and Suggesting a Morphologic Spectrum (Atypical Spindle Cell/Pleomorphic Lipomatous Tumor)," *Am. J. Surg. Pathol.*, 2017, doi: 10.1097/PAS.000000000000936.
- F. Bilqees, K. Samina, T. Mohammad, and Khaleeq-uz-Zamaan, "MORPHOLOGICAL PATTERN AND FREQUENCY OF CENTRAL NERVOUS SYSTEM TUMOURS IN CHILDREN," J. Ayub Med. Coll. Abbottabad, 2016.
- [10] A. Bhat, C. Vijaya, and S. B. Rao, "Pseudoangiomatous variant of spindle cell lipoma: Report of a rare case," *Indian J. Pathol. Microbiol.*, 2016, doi: 10.4103/0377-4929.188142.