ORIGINAL RESEARCH

Variation in the origin of renal arteries from vertebral level in Western U.P. Population: An Angiographic Evaluation.

Dr. Bhimsen Tyagi¹, Shaily Saxena², Dr. (Major)Vinay Kumar³

¹Associate Professor, Department of Anatomy, Venkateshwar University, Gajraula, U.P.
 ²Tutor, Department of Anatomy, Venkateshwar University, Gajraula, U.P, India.
 ³HOD & Professor, Department of Anatomy, Venkateshwar University, Gajraula, U.P,India.

Correspondence:

Shaily Saxena

Tutor, Department of Anatomy, Venkateshwar University, Gajraula, Uttar Pradesh, India

ABSTRACT

Background- Variations of renal artery are common in general population and gained importance because of the wide spread development in renal transplantation surgery. The purpose of this retrospective study was to evaluate the prevalence of variations in the origin of right and left Renal arteries at Vertebral level.

Method and materials- The data was collected by using CT Scan machine G.E 64 slice with software Syngo angiography of 100 patients was collected. CT angiography scan was made and thin slices (0.6 mm) axial images were obtained. The variation in the origin of renal arteries at the level of vertebral column can be evaluate by 3-D CT angiography results were analyzed. A correlation is considered significant when p < 0.05. Most of the possible correlations were examined. For comparing continuous variables, the t-test was applied. All the statistical analysis was done by SPSS software.

Result - The most frequent position of RRA origin at vertebral level L1 LP are 32 %, L1 MP are 16%, L1UP are 8% and also L2 UP are 32%, L2 MP are 10%, L2 LP are 2% cases. Vertebral levels of left renal arteries L1 LP are maximum in 38 % cases. Others are L2 UP in 32%, L1 MP 20%, L2 MP 6% and L1 UP & L2 LP are 2% in each cases.

Conclusion- In our study, Mostly renal arteries are arising in between upper part of L1 to the lower part of the L2 vertebrae.

Keywords- Computed Tomography, Right Renal Artery, Left Renal Artery, Upper Part, Middle Part, Lower Part.

INTRODUCTION

A pair of kidneys situated in abdominal cavity in between T12-L3 Vertebrae. Hilum of both kidneys is lies at L1 vertebrae. Each kidney is supplied by renal artery which is branch of abdominal aorta. Renal arteries are paired arteries arising laterally from the aorta just below the origin of superior mesenteric artery at the level of inter-vertebral disc between L1and L2vertebra. Right renal artery is longer than left renal artery, because abdominal aorta lies on the left side of vertebral column. A single renal artery to each kidney is present in approximately 70% of individuals. The arteries vary in their level of origin and in their calibre, obliquity and precise relations. The subdivisions of the renal arteries are described sequentially as segmental, lobar, interlobar, arcuate and interlobular arteries and afferent and efferent glomerular arterioles.

Variations of renal artery are common in general population and gained importance because of the wide spread development in renal transplantation surgery. A thorough knowledge of

ISSN 2515-8260 Volume 09, Issue 01, 2022

morphological variations of the renal arteries is important for renal transplant surgery as well as for other uroradiological procedures, management of renovascular hypertension, renal trauma and hydronephrosis (5, 6).

The variation in the origin of renal arteries at the level of vertebral column can be evaluated by the Computed Tomography (CT) Angiography. The accuracy of CT Angiography in the evaluation of renal origin varies between 95% to 100%.

The power of contemporary CTA is seen in many ways. For the patient, a comprehensive angiographic study requires only intravenous contrast injection and 10 minutes to 15 minutes in the scanner. For the referring physician, angiographic studies can now be reviewed and therapeutic options considered, allowing the referring physician to participate in the management of the patient before they learn that stunting or bypass grafting has been performed. Because there is little risk for most patients who undergo CTA, there will likely be greater referral for early diagnosis of vascular conditions compared to timing of invasive angiography with its incumbent procedure-related risks. (4).

AIMS AND OBJECTIVE

The Aim of this retrospective study was to evaluate the prevalence of variations in origin of right and left Renal arteries at Vertebral level.

METHOD AND MATERIALS

The data was collected by using CT Scan machine G.E 64 slice with software Syngo angiography of 100 patients was collected.

SAMPLE SIZE

Ct angiogram more than 50 male and 50 females subjects were included in the study.

INCLUSION CRITERIA

Subjects who was free of any signs & symptoms related to kidney pathology

EXCLUSION CRITERIA

Subjects who have

- Hydronephrosis
- Renal calculi
- Arterial pathology such as aneurysm or tumours.

METHODOLOGY

CT angiography was randomly selected from the records of patients who were referred for the scan during the period between June 2014 to June 2015 to from - Dr. O. P. Gupta Imaging center, Meerut.

MEASUREMENTS

- To cover the whole abdominal aorta in each patient, spiral CT angiography scan was made and thin slices (0.6 mm) axial images were obtained.
- Both sagittal and coronal images were reconstructed. 3-D reconstruction was done from the data gained by the spiral CT examination.
- Manipulation of the 3-D images was done by rotation to get the correct planes and deletion of unnecessary anatomical details to clarify the renal artery away from superimposed structures.
- Data were saved to a portable hard disk. The 3-D CT angiography results were analyzed to study the parameter such as: the vertebral level.

ISSN 2515-8260 Volume 09, Issue 01, 2022

The vertebral bodies were divided into upper, middle and lower thirds. All the distances were measured by software program. In order to obtain the centre of the origin of each vessel was taken as the recordable point of origin.

STATISTICAL ANALYSIS

A correlation is considered significant when p < 0.05. Most of the possible correlations were examined. The results were recorded in the form of tables and then were subjected to statistical analysis with the purpose of calculating the mean, and SD and finally the correlations between the observed distances. For comparing continuous variables, the t-test was applied. All the statistical analysis was done by SPSS software.

VERTEBRAL LEVEL OF RENAL ARTERIES

The vertebral level of origin of main renal arteries showed a wide range extending from upper part of L1 vertebra to lower part of the L2 vertebra.

RRA arised at vertebral level L1 LP are (n=16) 32 %, L1 MP are (n=8)16%, L1UP are (n=4) 8% and also L2 UP are (n=16)32%, L2 MP are (n=5)10%, L2 LP are (n=1) 2% cases.

Vertebral level- VL of RRAs									
		Frequency	Percent	Valid Percent	Cumulative Percent				
	L1 LP	16	32.0	32.0	32.0				
	L1 MP	8	16.0	16.0	48.0				
	L1 UP	4	8.0	8.0	56.0				
	L2 LP	1	2.0	2.0	58.0				
	L2 MP	5	10.0	10.0	68.0				
Valid	L2 UP	16	32.0	32.0	100.0				
	Total	50	100.0	100.0					

Table 1.5: Vertebral level of Main RRA.

Vertebral levels of left renal arteries L1 LP are maximum in (n=19) 38 % cases. Others are L2 UP in (n=16) 32%, L1 MP (n=10)20%, L2 MP(n=3) 6% and L1 UP & L2 LP are (n=1)2% in each cases.

VL of LRAs										
		Frequency	Percent	Valid Percent	Cumulative Percent					
	L1 LP	19	38.0	38.0	38.0					
	L1 MP	10	20.0	20.0	58.0					
	L1 UP	1	2.0	2.0	60.0					
	L2 LP	1	2.0	2.0	62.0					
	L2 MP	3	6.0	6.0	68.0					
Valid	L2 UP	16	32.0	32.0	100.0					
	Total	50	100.0	100.0						

 Table 1.6-Vertebral level of Main LRA

European Journal of Molecular & Clinical Medicine

ISSN 2515-8260 Volume 08, Issue 03, 2021

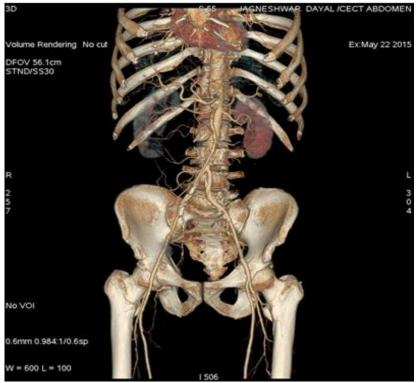

Fig.15 - Vertebral level of origin of right and left renal arteries(from L1MP).

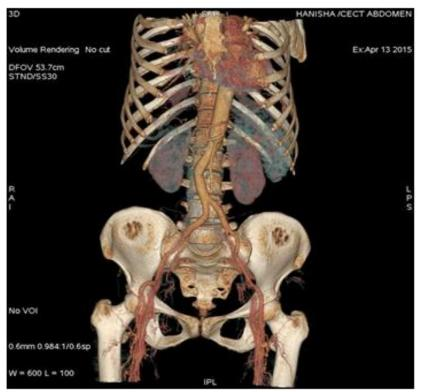

Fig. 16: Vertebral level of origin of right and left renal arteries(from L1LP at RT. & L2UP at Lt Side).

ISSN 2515-8260 Volume 08, Issue 03, 2021

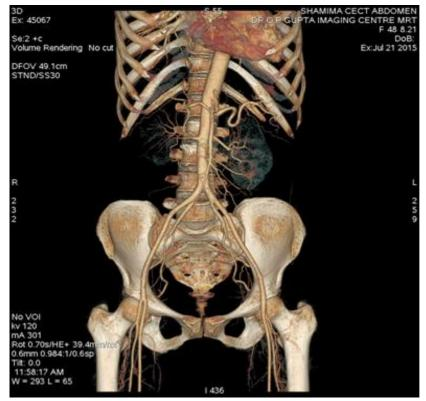

Fig. 17: Vertebral level of origin of right and left renal arteries(from L2LP both sides).

DISCUSSION

The vertebral level of origin of main renal arteries extending from the level of upper margin of L1 vertebra to the level of inter vertebral disc between L2-L3 vertebras. Only 24.53% of renal arteries on the right side and 20.75% on left side were seen to be originating at the level of inter vertebral disc between L1 and L2 which is normally described (38).

Extra left (accessory) RA was found in 6 patients (4 male and 2 female), whereas, extra right RA was found in 8 patients (5 male and 3 female). Overall extra RA was found in 14% of all cases. It was situated at the level between lower L2 and lower L3. (35).

A Saudi population study revealed that the peak and the median of the origin of the right RA is the level of lower third of L1 in 41% of cases. In agreement with this study, the median level of origin of the right RA is the lower part of L1 in cadaveric studies and by digital subtraction angiography. In other studies it arises at the level of the disc between L1- L2 (7, 19, 35).

Median level of origin of the left RA is the disc between L1 and L2. In 76 % of the cases in his study, the level of origin is the disc between L1 and L2 and the upper part of L2. The median level of origin of the left RA in one study by digital subtraction angiography is at the level of the upper part of L2. (7, 19) stated that, the level of left renal artery is the lower part of L1 vertebrae. The right RA is emerging a little higher than the left one.

According to the classic anatomic descriptions, as well as in a research on the origin of the renal arteries in human foetuses (5) and the study on the origin of the renal arteries by angiography renal arteries originating between the vertebrae L1 and L2 were more frequently found, both in the right and left sides. The RAs may arise from the aorta at a point lower than usual, according to the position of the kidneys, and they also tend to be lower in older persons (7).

In our study the vertebral level of origin of main renal arteries showed a wide range extending from upper part of L1 vertebra to lower part of the L2 vertebra.RRA in 32% cases aroused from LP of L1 vertebra and 32% aroused from UP of L2 vertebra, While LRA in

38% cases aroused from LP of L1 vertebra and 32% aroused from UP of L2 vertebra. Renal artery showed a wide range of variation and the results should be kept in mind when a non-invasive diagnostic search is performed for renal artery stenosis, or when renal surgery related to renal arteries is performed.

The vertebral level of origin of main renal arteries showed a wide range extending from upper part of L1 vertebra to lower part of the L2 vertebra.

Vertebral levels of RRAs at L1 LP are (n=16) 32 %, L1 MP are (n=8)16%, L1UP are (n=4) 8% and also L2 UP are (n=16)32%, L2 MP are (n=5)10%, L2 LP are (n=1) 2% cases.

Vertebral levels of LRAs L1 LP are maximum in (n=19) 38 % cases. Others are L2 UP in (n=16) 32% , L1 MP (n=10)20%, L2 MP (n=3) 6% and L1 UP & L2 LP are (n=1)2% in each cases.

COMPARISON (SIDEWISE) OF THE VERTEBRAL LEVEL OF ORIGIN OF RENAL ARTERY IN DIFFERENT STUDIES

The RAs may arise from the aorta at a point lower than usual, according to the position of the kidneys, and they also tend to be lower in older persons (7).

In a cadaveric study 92% renal arteries are found both sides. (51)

A CT Angiographic study Right and Left renal artery aroused between inter vertebral disc of L1 & L2 are 37% at right side and 38.9% at Left side. (52)

		Origin at IV	D L1 & L2	in between L1UP to L2LP	
		RIGHT SIDE	LEFT SIDE	RIGHT SIDE	LEFT SIDE
Authors	Type of study	(in %)	(in %)	(in %)	(in %)
Ozkan et al	Conventional	23	22	98	97
(2006)	Angio				
Palmieri et al	CTA	38.8	35.7	94.8	91.4
(2011)					
Parkash et al	Cadaveric	-	-	92	92
(2011)					
Gumus et al	CTA	37	38.9	-	-
(2012)					
Anshu					
Mishra et al	CTA	24.53	20.75	96.22	96.22
(2014)					
Present	CTA	-	-	100	100
Study					

Table 2.3 – Comparative study (sidewise) of the vertebral level of origin of renal artery in different studies

CONCLUSION

This study was performed using CT angiography of 100 patients showed that the renal arteries present a broad spectrum of variability in their morphological expression respecting their originating and Moreover, the main renal arteries are arising in between upper part of L1 to the lower part of the L2 vertebrae.

REFERENCES

- 1. Gray's anatomy 40th edition: Sujan standrings: Churchil Livingstone: Elsevier.
- 2. Brodel, 1911. Brodel M: The intrinsic blood-vessels of the kidney and their significance in nephrotomy. *John Hopkins Hosp Bull* 1911, 12:10-13.
- 3. Keith L. Moor, 6th edition, Clinical oriented anatomy, Lippincott Williams & Wilkins

Philadelphia.

- 4. Bart L. Dolmatch, The history of CT Angiography, Endovascular today, july 2005:23-30.
- 5. Cicekcibasi, A.E., Ziylan, T., Salbacak, A., Seker, M., Buyukmumcu, M. and Tuncer, I.. An investigation of the origin, localization and variations of the renal arteries in human fetuses and their clinical relevance. *Ann Anat*, 2005,187: 421–427.
- 6. Mazzucchi, E., Souza, A., Nahas, W.C., Antonopoulos, I.M., Piovesan, A.C. and Arap, S. Surgical complications after renal transplantation in grafts with multiple arteries. *Int Braz J Urol*, 2005, 31: 125–130.
- 7. Ozkan, U., Oguzkurt, L., Tercan, F., Kizilkiliç, O., Koç, Z. and Koca, N. 2006 Renal artery origins and variations: angiographing evaluation of 855 consecutive patients. *Diagn Interv Radiol, 2006*, 12: 183-6.
- Khamanarong, K., Prachaney, P., Utaravichien, A., Tong-Un, T. and Sripaoraya, K. 2004. Anatomy of renal arterial supply, *Clin Anat*, 17: 334-6. Khamanarong, K., Prachaney, P., Utaravichien, A., Tong-Un, T. and Sripaoraya, K. Anatomy of renal arterial supply, *Clin Anat*, 2004,17: 334-6.
- Satyapal, K.S., Haffejee, A.A., Singh, B., Ramsaroop, L., Robbs, J.V. and Kalideen, I.M..Additional renal arteries incidence and morphometry. *Surg Radiol Anat*, 2001, 23: 33-8
- 10. Odman, P. and Ranniger, K., 1968. The location of the renal arteries an angiography and postmortem study. *Am. J. Roentgenol, 1968*,104:283-86.
- Rubin, G.D., Alfrey, E.J., Dake, M.D., Semba, C.P., Sommer, F.G., Kuo, P.C., Dafoe, D.C., Waskerwitz, J.A., Bloch, D.A. and Jeffrey, R.B. 1995. Assessment of living renal donorswith spiral CT. *Radiology* 1995, 195(2):457-62.
- 12. Rawat, K.S. 2006. CT angiography in evaluation of vascular anatomy and prevalence of vascular variants in upper abdomen in cancer patients. *Ind Radiol Imag 2006*,16:457-61.2011, 4:12–14.
- 13. Keen EN. Origin of renal arteries from the aorta. Acta Anat (Basel) 1981, 110(4):285-6.
- 14. Kosinski H. Variability of places of origin of the human renal arteries. Folia Morphol 1994, 53(2):111-6.
- 15. Ajmani, ML and Ajmani K. To study the intrarenal vascular segments of human kidney by corrosion cast technique. Anat Anz 1983, 154(4):293-303.
- 16. Garti I, Nissenkorn I, Lerner M. Common origin of inferior mesenteric and main renal artery. Eur. Urol 1986, 12:215-6.
- 17. Ozan H, Alemdaroglu A, Sinav A, Gümüsalan Y. Location of the ostia of the renal arteries in the aorta. Surg Radiol Anat 1997, 19(4):245-7.
- 18. Yahel J and Arensburg B. The topographic relationships visceral branches of the aorta. Clin Anat 1998, 11(5):304-9.
- 19. Pennington N and Soames RW. The anterior visceral branches of the abdominal aorta and their relationship to the renal arteries. Surg Radiol Anat, 2005, 27(5):395-403.
- 20. Beregi JP, Prat A, Willoteaux S, Vasseur MA, Boularand V, Desmoucelle F. Covered stents in the treatment of peripheral arterial aneurysms:procedural results and midterm follow-up. Cardiovasc. Intervent. Radiol 1999, 22(1):13-9.
- 21. Rao M et. al. Bilateral prehilar multiple branching of renal arteries: A case report and literature review, Kathmandu University Medical Journal 2006, Vol. 4, (15): 345-348
- 22. Turba UC, Uflacker R, Bozlar U, Hagspiel KD.Normal renal arterial anatomy assessed by multidetector CT angiography: are there differences between men and women?. Clin Anat, 2009,22(2):236-42.
- 23. El Fettouh HA, Herts BR, Nimeh T, Wirth SL, Caplin A, Sands M, Ramani AP, Kaouk J, Goldfarb DA, Gill IS. Prospective comparisson of 3-dimensional volume rendered computerized tomography and conventional renal arteriography for surgical planning in

patients undergoing laparoscopic donor nephrectomy. J Urol 2003,170(1):57-60.

- 24. A. B. Shakeri F. Seyednejad et.al. Bipolar supernumerary renal artery, Surg Radiol Anat, 2006, 29: 89-92.
- 25. Tarzamni MK, Nezami N, Rashid RJ, Argani H, Hajealioghli P, Ghorashi S. Anatomical differences in the right and left renal arterial patterns. Folia Morphol, 2008, 67(2):104-10.
- 26. Julius A. Ogeng[®]o et. al. Variant anatomy of renal arteries in a Kenyan population, Ann Transplant, 2010, 15(1): 40-45.
- 27. Breno Jose Palmieri et. al. Study of arterial pattern of 200 renal pedicle through Angiotomography, Rev. Col. Bras. Cir. 2011, 38(2): 116-121.
- 28. Kimberly A. Addis et. al. CT Angiography: In Vitro Comparison of Five Reconstruction Methods, AJR, 2001, 177:1171-76.
- 29. Amudha Govindarajan et. al. Right ectopic kidney with rare vascular variations, International Journal of Anatomical Variations
- 30. Selma Uysal Ramadan et. al. Can renal dimensions and the main renal artery diameter indicate the presence of an accessory renal artery? A 64-slice CT study, Diagn Interv Radiol 2011,17:266–271
- Chittapuram Srinivasan Ramesh BABU et.al. MDCT angiographic evaluation of multiple renal arteries – a case report, International Journal of Anatomical Variations 2012,5: 137– 140
- 32. Raghavendra V. P et. al. Renal Apical Segmental Artery Variations and their surgical importance, Journal of Clinical and Diagnostic Research., 2012, 1-4.
- 33. Krunal Chauhan et. al.VARIANT ORIGIN OF RENAL ARTERIES AND ITS CLINICAL IMPLICATION, *CIBTech Journal of Surgery*, 2013, Vol. 2 (2):7-12
- 34. Alia Amin et. al. Aberrant Renal Arteries And Their Clinical Significance, Biomedica , 2013, Vol. 29:108-11.
- 35. Mohamed Atif A Said Ahmed, et al., morphometric Study of the Renal Arteries in Saudi Population from Aseer Region Using 3-D MDCT Angiography, Scince and Nature, 2013, 2(2): 41-45.
- 36. Dr. Padmaja Vasi et.al. A Case Report On Accessory Renal Artery and Accessory Renal Vein in Right Kidney, *IOSR Journal of Dental and Medical Sciences*, 2013 Volume 7 (4):29-31
- 37. Chandragirish S et. al. STUDY ON VARIATIONS OF POSTERIOR DIVISION OF RENAL ARTERY, *Int J Anat Res* 2014, Vol 2(4):709-11.
- 38. Anshu Mishra et.al., Variation in Number and Vertebral Level of Origin of Renal Artery in North Indian Population, J. Biol. Chem. Res., 2014, Vol 31(1): 182-191.
- 39. Sharma M et. al. Accessory Renal Artery –A Case Report, *Sch J Med Case Rep 2014*, 2(4):294-296.
- 40. Kishor Bhandari et. al. Study on Variation in the Origin of Renal Artery, *IOSR Journal of Dental and Medical Science*, 2014, Volume 13(2): 55-57.
- 41. Konstantions Natsis et. al. A morphometric study of multiple renal arteries in Greek population and a systematic review, *Rom J Morphol Embryol* 2014, 55 (3):1111–1122.
- 42. Petru Matusz et. al. Single ectopic thoracic renal artery associated with a normal kidney position and renal artery stenosis: a case report and review of literature, *Rom J Morphol Embryol* 2015, 56(2):557–562
- 43. Gollamandala Syamala et. al.Morphology and Variations of Renal Artery Pattern: A Case Report, OSR Journal of Dental and Medical Sciences, 2015Volume 14(4):29-31
- 44. Zhang, J., Hu, X., Yin, X., Huang, T., Ren, L. and Yin, H. The role of multi-detector row CT in evaluation of living renal donors. Chin J Organ Transplant (Chin), 2009,30: 419-421.
- 45. Flechner SM. Renal transplantation. In Tanagho EA, McAninch JW (eds): Smith's

General Urology.New York: McGraw-Hill 2007:546.

- 46. Aytac SK, Yigit H, Sancak T. Correlation between the diameter of the main renal artery and the presence of an accessory renal artery. J. Ultrasound Med, 2003, 22:433-9.
- 47. Raman S.S. Pojchamarnwipath S.M. and Mvangsomboon K. Surgically relevant Normal and variant Renal Parenchymal and vascular Anatomy in Pre-operative 16-MDCT Evaluation of potential Laparoscopic Renal Donors. AJR, 2007, 188: 105–14.
- 48. Saldarriaga B. Pinto S.A. and Ballesteros L.E. Morphological expression of the renal artery. A direct Anatomical study in a Colombian half-caste population. Int J Morphol, 2008, 26: 31– 38.
- 49. Ogeno J.A. Masaki C.O. Sinkeet S.R. Muthoka J.M. and Murunga A.K. Variant anatomy of renal arteries in a Kenyan population. Ann Transplant, 2010, 15(1):40-45.
- 50. Palmieri BJ, Petroianu A, Silva LC, Andrade LM, Alberti LR. Study of arterial pattern of 200 renal pedicle through angiotomography. Rev Col Bras Cir 2011, 38(2):116-21.
- 51. Prakash, Mokhasi, V., Rajini, T. and Shashirekha, M. The abdominal aorta and its branches: anatomical variations and clinical implications, Folia Morphol. 2011, 70(4): 282–286.
- 52. Gümüş, H., Bükte, Y., Ozdemir, E., Cetinçakmak, M.G., Tekbaş, G., Ekici, F., Onder, H. and Uyar, A. Variations of renal artery in 820 patients using 64-detector CT-angiography. Epub 2012,34(3):286-90.
- 53. Janschek EC, Rothe AU, Holzenbein TJ, Langer F, Brugger PC, Pokorny H. Anatomic basis of right renal vein extension for cadaveric kidney transplantation. Urology 2004, 63: 660-4.
- 54. Ramadan SU, Yigit H, Gokharman D, Tuncbilek I, Dolgun NA, Kosar P, Kosar U. Can renal dimensions and the main renal artery diameter indicate the presence of an accessory renal artery? A 64-slice CT study. Diagn Interv Radiol 2011, 17(3):266-71.
- 55. Panagouli E, Lolis E, Venieratos D. A morphometric study concerning the branching points of the main arteries in humans: relationships and correlations. Ann Anat 2001, 193(2):86-9.
- 56. Bates MC, Crotty B, Kavasmaneck C, Campbell JR. Renal artery angiography: "the right ipsilateral oblique" myth. Catheter Cardiovasc Interv. 2006, 67(2):283-7.
- 57. Wozniak WT. Origin of the renal arteries from sides of aorta.Folia Morphol (Warsz) 2000, 58(4):259-61.
- 58. Kim PA, Khilnani NM, Trost DW, Sos TA, Lee L. Fluoroscopic Landmarks for Optimal Visualization of the Proximal Renal Arteries .J Vascular and Interventional Radiology.1999, 10(1):37–9.
- 59. Dhar P and Lal K. Main and accessory renal arteries-a morphological study. Ital. J. Anat. Embryol 2005, 110(2):101-10.