# Hyponatremic Seizures and Adrenal Hypoplasia Congenita in a Neonate with Congenital Diaphragmatic Hernia

Pavan Kumar Reddy<sup>1</sup>, Shafath Ahmed<sup>2</sup>, Sundari<sup>3</sup>

<sup>1</sup>junior resident; Department of Pediatrics , Sree Balaji Medical College & Hospital ,chennai , India

ABSTRACT: Congenital diaphragmatic hernia (CDH) in neonates may occur as an isolated finding, in association with other anomalies, or as part of a genetic syndrome. We report the first case of an infant with CDH who presented with hyponatremic seizures due to adrenal hypoplasia congenita (AHC). The patient underwent repair of CDH defect. After an uncomplicated postoperative course while on discharge planning, he developed a seizure episode associated with severe hyponatremia and hyperkalemia. Extensive diagnostic workup revealed an NR0B1 gene variant confirming the diagnosis of X-linked AHC. The patient was eventually discharged home on hydrocortisone, fludrocortisone, and salt supplements. There are a few case reports of adrenal insuficiency in neonates with CDH, manifesting with symptoms before and immediately after reparative surgery. Clinical presentation of our patient was unique in manifesting as neonatal seizure secondary to severe hyponatremia after a stable postoperative phase. The patient's electrolytes and hemodynamic status remained stable before, during, and after surgery for CDH. This case underlines the importance of taking detailed family history and continued vigilance for signs and symptoms of adrenal insu ciency in infants with repaired CDH by pediatricians and intensivists.

### 1. INTRODUCTION

Congenital diaphragmatic hernia (CDH) in newborns is frequently associated with respiratory failure, persistent pulmonary hypertension, and catecholamine-resistant sys-temic hypotension. There is recently increased interest in understanding the potential role of adrenal insuficiency in catecholamine-resistant systemic hypotension in infants with CDH before and immediately after surgery [1]. Adrenal hypoplasia congenita (AHC), also known as congenital adrenal *hypoplasia*, is a disorder of adrenal development resulting in primary adrenal insuficiency. We report the first case of an infant with repaired CDH who presented with hyponatremic seizures due to AHC

## 2. CASE PRESENTATION

An Asian male infant was born by vaginal delivery at 39 weeks of gestation, with a birth weight of 3410 g, to a 34-year-old mother (gravida: 3; parity: 1; preterm: 0; mis-carriage: 1; liveborn: 1) with pregnancy notable for fetal diagnosis of left-sided CDH. Maternal

 $<sup>^2</sup>$ Professor , Department of Pediatrics , Sree Balaji Medical College & Hospital, chennai , India

<sup>&</sup>lt;sup>3</sup>Professor & HOD, Department of Pediatrics, Sree Balaji Medical College & Hospital, chennai, India

obstetrical history was significant for an ectopic pregnancy and an un-complicated birth of a healthy, term male infant. Family history was significant for a maternal uncle who died at 21 years of age and another maternal uncle and two maternal male cousins who died in early childhood, all due reportedly to adrenal issues. Given prenatal diagnosis and family his-tory, both parents underwent Sema4 expanded carrier screening with no significant findings. Both parents screened negative for congenital adrenal hyperplasia. Amniocentesis revealed karyotype as 46,XY.

Physical examination at birth was notable for decreased breath sounds on the left side of the chest consistent with CDH, scaphoid abdomen, upslanting palpebral fissure, high-arched palate, smooth philtrum, and mild ankyloglossia. Skin exam was normal with no hyperpigmentation. Testes were descended bilaterally with a normal phallus.

Preoperative renal ultrasound was significant for mild bilateral hydronephrosis. Echocardiogram on day of life 2 revealed moderate pulmonary hypertension. He underwent uncomplicated repair of CDH on day of life 3. He remained hemodynamically stable before, during, and in the im-mediate postoperative period. He was extubated on day of life 8, successfully transitioned to room air by day of life 10, and reached full oral feeds by day of life 14. On day of life 17, he was noted to have decreased oral feeding and a brief episode of self-resolved bradycardia. A rule-out-sepsis workup was initiated. Soon after, the patient developed a prolonged generalized seizure, unresponsive to in-travenous phenobarbital, and required emergent intubation.

Initial laboratory results were notable for severe hypo-natremia (Na<sup>+</sup>: 111 mmol/L) and hyperkalemia (K<sup>+</sup>: 9.2 mmol/ L), a glucose level of 51 mg/dL, an arterial pH of 7.49, and a bicarbonate level of 16 mmol/L (reference range: 25–32 mmol/

L) (Figures 1 and 2). He was treated with intravenous hy-pertonic saline, calcium gluconate, furosemide, an insulin infusion, dextrose 12.5% infusion, and albuterol nebulization. He was started on dopamine infusion secondary to systemic hypotension. Given this compilation of symptoms, adrenal insu ciency was suspected and hydrocortisone was initiated.

Over the next 48 hours, electrolyte derangements re-solved. Blood, urine, and cerebrospinal fluid cultures were negative, and antibiotics were discontinued. Magnetic res-onance imaging of the brain was normal. Initial video electroencephalogram was significant for epileptiform dis-charges but no seizures. An extensive endocrine evaluation was conducted. Some initial diagnostic labs were unable to be sent before the patient received hydrocortisone and hypertonic saline. Available labs were notable for low al-dosterone (5.4 ng/dL, reference range: 7–99 ng/dL), normal dehydroepiandrosterone sulfate (87  $\mu$ g/dL, reference range: 32–431  $\mu$ g/dL), and normal 17-hydroxyprogesterone (159 ng/dL, reference range: <199 ng/dL). The sample for plasma renin was of insu cient quantity. The cortisol level was sent after starting hydrocortisone and thus deemed inconclusive.

Renal sonogram revealed a normal right adrenal and nonvisualized left adrenal gland. In view of the unconfirmed etiology and unrevealing testing by then, the baby was trialed o hydrocortisone on day of life 22, but hyponatremia and hyperkalemia recurred the following day with Na<sup>+</sup> of 116 mmol/L and K<sup>+</sup> of 9.9 mmol/L. The repeat cortisol level at this time was normal at 10.1  $\mu$ g/dL, and renin and al-dosterone levels could not be obtained because of insu cient sample. Hydrocortisone was restarted, along with fludrocortisone and sodium chloride (NaCl) supplements.

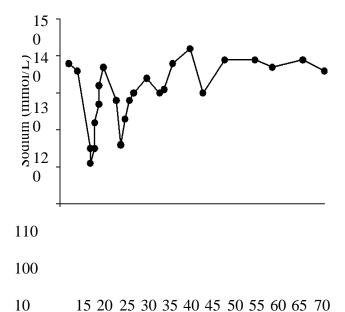

Day of life

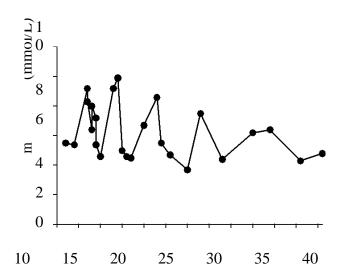

Enteral feeds were restarted with low mineral formula, Similac® PM 60/40. He had an additional episode of elec-trolyte derangement on day of life 43, which was managed by adjusting the dosage of hydrocortisone, fludrocortisone, and NaCl supplementation. Prior to discharge at 10 weeks of age, aldosterone remained low (3.8 ng/dL, reference range: 7–99 ng/dL), with normal renin levels (20.5 ng/ml/hr, reference range: 2.4–37 ng/mL/hr) on treatment. Newborn screening and microarray sent during admission were normal. He was subsequently discharged home on hydrocortisone, flu-drocortisone, and NaCl supplements.

We considered the diagnosis of congenital adrenal hy-poplasia (AHC) and requested DNA test of the *NR0B1* gene that is associated with AHC. Single gene sequencing and deletion/duplication analysis of the *NR0B1* gene (NM\_000475.4) identified a variant of uncertain significance (VUS): c.1142T>C (p.Leu381Pro). This variant has never been

reported before and is not present in population da-tabases [2]. Di erent missense variants at this codon have been reported in individuals a ected with X-linked AHC [3]. Missense pathogenic variants in *NR0B1* and the variant seen in our patient are located in the same protein domain [4]. These publications suggest that the leucine residue and the structural domain it resides may be critical for the *NR0B1* protein (DAX1) function [3, 4]. The mother was found to carry the same variant, which was absent in the 14-year-old una ected brother. Therefore, this variant is likely clinically significant and is consistent with a diagnosis of X-linked AHC in our patient.

At 15 months of age, the patient is receiving physical and feeding therapy for oropharyngeal dysphagia. He is walking, has words, and is increasing his solid intake. He is currently on physiologic hydrocortisone, fludrocortisone, and NaCl supplementation. He has not had any electrolyte abnor-malities since discharge from the hospital. He is followed every 2-3 months and will be monitored closely during adolescence for pubertal signs, as most children with AHC do not go into spontaneous puberty.

## 3. DISCUSSION

CDH occurs in about 1 in 4000 newborns every year [5]. It can occur as an isolated finding, as part of a genetic syn-drome (such as Cornelia de Lange and Fryns), as chro-mosomal abnormality (such as trisomies 18 and 21), or as a nonsyndromic set of findings [6]. Adrenal insu ciency may complicate the course of often-encountered catecholamine-resistant systemic hypotension in infants with CDH before corrective surgery and in a postoperative period of high stress [1]. To the best of our knowledge, this is the first case report of X-linked AHC in a patient with repaired CDH. Notably, the infant in our case did not show any signs and symptoms of adrenal insu ciency in the period of acute stress such as major surgery.

The di erential for neonatal seizures is very diverse, including ischemic or hemorrhagic infarcts, meningitis, electrolyte derangements, and congenital anomalies or syndromes. Given our patient's clinical presentation and medical and family history, several diagnoses were con-sidered including congenital adrenal hyperplasia, pseu-doaldosteronism, and aldosterone synthase deficiency. Classic congenital adrenal hyperplasia was considered un-likely due to normal 17-hydroxyprogesterone level, normal newborn screens, and prenatal screening of the mother. Pseudoaldosteronism is typically associated with elevated aldosterone levels and thus was ruled out. In addition, al-dosterone synthase deficiency type 1, where 18-hydroxycorticosterone is deficient with undetectable aldosterone levels, and type 2, where it is overproduced, with low to low-normal levels of aldosterone, were considered. One limitation we faced during evaluation was the inability to obtain steroid levels prior to the administration of glucocorticoids and mineralocorticoids.

Primary adrenal failure is a life-threatening condition that can be caused by a range of etiologies, including au-toimmune, metabolic, and developmental disorders. The nuclear receptors DAX1 and steroidogenic factor 1 play an important role in adrenal and testicular development and function, and mutations in these transcription factors have been found in patients with adrenal hypoplasia [7, 8]. Adrenal insu ciency presents acutely, frequently in the neonatal period, with vomiting, hypoglycemia, feeding in-tolerance, and hypovolemic shock [9, 10].

About 1 in 12,500 newborn babies each year is born with AHC [7]. It results in primary adrenal insu ciency and has variable presentations. It can occur with several inheritance

patterns such as X-linked AHC, with autoso-mal recessive forms, or as part of a syndrome. X-linked AHC accounts for half of the adrenal failure in boys not caused by congenital adrenal hyperplasia, autoimmune disease, or adrenoleukodystrophy [11]. It is caused by the mutations in the NROB1 gene that codes for the DAX1 nuclear transcription factor. Approximately half of the males present with AHC in early infancy. In others, the course is indolent, with progressive, chronic adrenal in-su ciency. A typical lab presentation is hyponatremia, hyperkalemia, low aldosterone, low cortisol, and high adrenocorticotropic hormone. Interestingly, aldosterone deficiency has been found to precede cortisol deficiency, and some case series have described normal plasma cortisol at presentation, with decline over the first 6 months [12]. This may explain the relatively normal value on our ran-dom sample and the fact that the patient endured major surgery on day of life 3 without decompensation. The mainstay of medical management involves replacement of glucocorticoids and mineralocorticoids along with NaCl supplementation [13]. AHC may be associated with hypogonadotropic hypogonadism. Gonadotropins are the only pituitary deficits usually seen in the syndrome, as the production of other pituitary hormones is normal. Tes-tosterone therapy may be required during adolescence for pubertal failure [12]. Female carriers are mostly una ected. Therefore, a detailed family history, close monitoring, and a follow-up with genetics counselor are important for pre-venting life-threatening adrenal crises in close male rela-tives. In our patient, there was a remarkable family history of adrenal disorders with multiple close male relatives dying in early childhood, which helped in ultimately get-ting to the final diagnosis.

There have been reports of patients with genetically confirmed AHC whose presentations and laboratory ab-normalities were consistent with congenital adrenal hy-perplasia, highlighting the importance of confirmatory testing in cases of unexplained adrenal insu ciency in neonates [14]. While previous publications have described adrenal insu ciency in infants with CDH perioperatively [1], this patient exhibited no symptoms until his third week of life. In a patient population such as this, where feeding intolerance is not uncommon, it may prove prudent to check serum electrolytes and to take detailed family history during primary care visits.

#### 4. REFERENCES

- [1] B. D. Kamath, L. Fashaw, and J. P. Kinsella, "Adrenal in-su ciency in newborns with congenital diaphragmatic her-nia," *Journal of Pediatrics*, vol. 156, no. 3, pp. 495–497, 2010.
- [2] M. Lek, K. J. Karczewski, E. V. Minikel et al., "Analysis of protein-coding genetic variation in 60,706 humans," *Nature*, vol. 536, no. 7616, pp. 285–291, 2016.
- [3] J. C. Achermann, B. L. Silverman, R. L. Habiby, and J L. Jameson, "Presymptomatic diagnosis of X-linked adrenal hypoplasia congenita by analysis of DAX1," *Journal of Pe-diatrics*, vol. 137, no. 6, pp. 878–881, 2000.
- [4] Y.-H. Zhang, W. Guo, R. L. Wagner et al., "DAX1 mutations map to putative structural domains in a deduced three-dimensional model," *American Journal of Human Genetics*, vol. 62, no. 4, pp. 855–864, 1998.
- [5] H. Skari, K. Bjornland, G. Haugen, T. Egeland, and R Emblem, "Congenital diaphragmatic hernia: a meta-analysis of mortality factors," *Journal of Pediatric Surgery*, vol. 35, no. 8, pp. 1187–1197, 2000.
- [6] M. Longoni, B. R. Pober, and F. A. High, "Congenital Di-aphragmatic Hernia Overview," in *GeneReviews((R))*, M P. Adam and H. H. Ardinger, Eds., University of Wash-ington, Seattle, WA, USA, 1993.

- [7] L. Lin, W.-X. Gu, G. Ozisik et al., "Analysis of DAX1 (NR0B1) and steroidogenic factor-1 (NR5A1) in children and adults with primary adrenal failure: ten years' experience," *Oe Journal of Clinical Endocrinology & Metabolism*, vol. 91, no. 8, pp. 3048–3054, 2006.
- [8] B. Wheeler, P. M. George, K. MacKenzie, P. Hunt, H. C. Potter, and C. M. Florkowski, "\*ree cases of congenital adrenal hypoplasia with novel mutations in the (NROB1) DAX-1 gene," *Annals of Clinical Biochemistry*, vol. 45, no. 6, pp. 606–609, 2008.
- [9] A. A. Verrijn Stuart, G. Ozisik, M. A. de Vroede et al., "An amino-terminal DAX1 (NROB1) missense mutation associ-ated with isolated mineralocorticoid deficiency," *0e Journal of Clinical Endocrinology & Metabolism*, vol. 92, no. 3, pp. 755–761, 2007.
- [10] E. Wiltshire, J. J. Couper, C. Rodda, J. L. Jameson et al., "Variable. 8,