# Molecular And Diagnostic Study Of Cutaneous Leishmaniasis Species By Nested-PCR Technique In Babylon Province/ Iraq

Iman K. Kadhim<sup>1</sup> & Prof. Dr.Maher A. Al-Quraishi<sup>2</sup>

<sup>1</sup>Master's student in Department of biology, Collage of science, University of Babylon, Babylon, Iraq.

<sup>2</sup> A doctoral lecturer in Medical Parasitology in the Department of biology, Collage of science, University of Babylon, Babylon, Iraq.:

Emails: <sup>1</sup>imanK.Kadhim948@yahoo.com, <sup>2</sup>Alquraishi\_maher@yahoo.com

Abstract: The study included identification of Leishmania parasite from cases of cutaneous leishmaniasis, by examination of smears from patients and Nested-PCR technique, Out of 215 cases suspected for cutaneous leishmaniasis included (61) pus and (178) tissue these pus sample were diagnosed by direct smear method to see the Amastgote phase. The cases included in this study belonged to some hospitals in the Babylon as Morjan Medical City Hospital (24), Musayyib General Hospital(17), Thu Al-Kifl General Hospital (29) and Hashimyah General Hospital(145), during the period from (October 2019 to March 2020). According to stain results, (60.6%) from the (61) total pus sample cases were positive to giemsa stain and after that used the DNA extraction from total number (215) sample in Nested–PCR and the results appear in percent (82.7%) ,these percent divided in to (20.7%) to Leishmania. Tropica and (79.2%) to Leishmania. Major. The study aimed to detection of Leishmania species in Babylon province.

Keywords: Cutaneous leishmaniasis, Leishmania, Nested-PCR, Leishmania major, Leishmania Tropic, Babylon province, Iraq.

## 1. INTRODUCTION

Leishmaniasis is a disease spread through the bites of a female sandfly and triggered through different varieties of leishmaniasis, which is expressed in three main clinical shapes: cutaneous, mucous and visceral leishmaniasis (1–4). Prevalent in tropical and subtropical regions, about (12) million people are affected in 98 countries, with (350) million people more at infection risk worldwide (5,6) mostly reported from Afghanistan, Algeria, Pakistan, Saudi Arabia, Iran, Iraq, Peru and Brazil (7–9). Cutaneous leishmaniasis exists in at least two shapes (10): 1.Amastigote from Leishmania was elliptical and non-flagellated, 3-5  $\mu$ m long. 2. Promastigote was a cutaneous type contained in the host sand fly. Worldwide, vector-borne transmission is the most common mode of transmission. Other theories of transmission could occur, such as person-to-person transmission, occupational, sexual, congenital, and injection (11–13). Cutaneous Leishmaniasis cases were more abundant in winter, with a peak in February. The rate of infection then started to decline from April and reaches its lowest in July and August (14).

Cutaneous Leshimaniasis, commonly known as called Baghdad boil, is a very old disease in Iraq. It is a less severe of disease which manifests self-healing ulcers. Leishmania major and Leishmania tropica are causative agents of Cutaneous Leishmaniasis in Iraq (15). The first demonstration of the parasite of CL in Baghdad was by (Wenyon, 1911). (16) noted the relation of the disease to Phlebotomus sergenti. In 1930 they were able to infect a human volunteer with Baghdad canine strain and produced a lesion identical to Baghdad boil.

A total reported cases of Leishmaniasis infections in the period from 2008 to 2015 in Iraq, were 17001 cases were reported ranging from the (2.9 - 10.5) / 100, 000 individuals. The greatest number of cases were noted in the year 2015 (4000 cases) (17). There are about 30 known species of Leishmaniasis, and more than 10 species that are medically and veterinarily important (18,19). Leishmaniasis is one of the six important infections on the WHO list of tropical diseases research (20).

According to species of parasite and immune response of the patients, the symptoms differ in regions, that beginning as erythematous papule, increase in size producing a nodule, ulcerate and crusts (21,22). The azoonotic type is caused by Leishmania major and anthroponotic type is caused by Leishmania tropica (23,24).

Leishmaniasis is transmitted by sand flies which leads to parasite inoculation into skin after a bite. The lesions occur as inflammatory erythematous papules which further develop to nodules and crust in the center of the lesion. The lesions are painless and heal spontaneously after several months, and sometimes develop in to disfiguring permanent scars (25). CL caused by *L.tropica* and *L.major* are indistinguishable on clinical bases as both erupt in the same way. The size of the lesion ranges from a few millimeters to 4 centimeter or more. The site and number of lesions are an indication of the type of CL. *L. major* usually presents as multiple lesions more than 3 millimeters in diameter and L. tropica is more often on the nose (26).

The type of lesion developing in susceptible patients after a bite from a sand fly is dependent on the number of promastigotes inoculums, numbers of bites received, pre existing state of immunity strain of Leishmania, age of patient and type of sand fly (29). The flagellated promastigote stage is transmitted to the mammalian host by the bite of an infected sand fly during a blood meal. Neutrophils are the first cells recruited to the site of the bite and take up promastigotes by phagocytosis[39]. Parasites are then taken up by dendritic cells and macrophages, either via phagocytosis of free parasites or of infected neutrophils (30).

The parasite Leishmaniasis is also capable of infecting fibroblasts, which may serve as a reservoir of infection (31), note that the parasites undergo incubation for a period of weeks or months before they show and the skin develops at the site of the biting and become red in color. After that , it ulcerate and possibly gets injured. Secondary bacteria in many species, for example L. major often heal the lesion spontaneously with scarring atrophic and formed leaching in disease Leishmaniasis in the skin site of the bite contains the macrophages in the first place as well as the cells of lymphocyte cells and plasma (32).

Molecular diagnosis may depend on the parasite examination so that only parasites fragments are identified. This technique has nearly 100 percent access to privacy and response values, but these values can vary depending on the types of samples (33). Leishmania species recognition is important for the assessment of clinical prognosis and a species therapeutic approach (34). Nested PCR is one of the better parasite genome parts for sequencing to classify multiple Leishmania species (35).

## 2. MATERIALS AND METHODOLOGIES

#### 2.1. Specimen collection and diagnosis

Two hundred fifteen samples (pus and tissue) from patients with skin lesion suspected of cutaneous leishmaniasis (CL) patients through the period from October/ 2019 to March / 2020 in the out patients clinic of the dermatology department in Morjan Medical City Hospital, Musayyib General Hospital, Thu Al-Kifl General Hospital and Hashimyah General Hospital, Babylon Province in Iraq. Cases were diagnosed clinically by a special dermatologist as cutaneous Leishmaniasis and confirmed as CL patients based on clinical symptoms and parasitological parameters. The samples were aspirated from the edges of the skin lesions examined in the advanced parasitology laboratory and DNA laboratory in the Biology department / College of Science-Babylon University at first by direct smear method to see the Amastigote phase and also samples preserved in deepfreeze (-20 °C) for molecular analysis by Nested- PCR technique for all sample because this method more sensitive and to identify different Leishmania species (40) thru working of this study occurred.

#### 2.2. DNA Extraction

Genomic DNA was extracted from specimen of skin lesion by using g SYAN DNA Extraction Kit, the manufacturer's instructions (Geneaid USA). The purified DNA kept at -20 °C for later analysis.

2.3. Molecular Assays.

#### A. Designing Primer for ITS2 amplification

Designing Primers earlier and utilized to amplify a 230 bp product in L. major, a 215 bp product in L. tropica. The external primers, Leish out F (5'-AAA CTC CTC TCT GGT GCT TGC-3') and Leish out R

(5'-AAA CAA AGG TTG TCG GGG G-3'), and internal primers, Leish in F (5'-AAT TCA ACT TCG CGT TGG CC-3') and Leish in R (5'-CCT CTC TTT TTT CTC TGT GC3')

The

primers were design by (40,41) and provided by (macrogen company, Korea)

## B. Nested-PCR

It has been utilized nested-PCR to classify the organisms of Leishmania. The PCR cases and parameters have been described as previously with the minor modification (40). All samples (215) have been checked (40). Nested PCR was performed, the total volume of component of primary reaction was 25  $\mu$ L, involving 1 $\mu$ L, Genomic DNA, 1  $\mu$ L of each primers and 12  $\mu$ L. master combination (Polymerase Taq DNA, 2X Red Master Mixture , Amplicon, Germany) and 10 $\mu$ L H2O. The first-round PCR was conducted under the listing cases: first denaturation at 95 ° C for 5 minutes; accompanied by 35 cycles of denaturation at 95 ° C for 30 s; annealing at 56 ° C for 30 s; and extension at 72 ° C for 45 s; and a final extension at 72 ° C for 5 minutes. AdditionallyIn the second round (nested) PCR the PCR materials of the positive controls of the first round PCR were utilized as the same first round exception for annealing at 58 ° C for 30 s.

## C. Gel electrophoresis

PCR materials were examined by loading in 1 per cent Agarose gel comprising  $3\mu L$  of ethidium bromide and electrical current was visualized at 75 v, 20 mA for 1 hour (10µl in each well).

## **3. RESULTS AND DISCUSSIONS**

Result	No.	%	X2	P value
Positive	37	60.6 %	2.770	0.096
Negative	24	39.3 %		
Total	61	100 %		
at this group value $S: D > 0.05$ Nor Significant				

Table 1. Results of parasitological examination by Giemsa stain.

X2: represent chi-square value S: P > 0.05 Non- Significant

This table illustrate positive sample in percent (60.6 %) from the total number (61), this result was in agreement with what was reported by (42,43). These technigues have limited sensitivities because they require direct visualization of the parasites and the paucity of parasites within the lesion is a hallmark of lesions with old age. Leishmania species recognition is important for evaluating the clinical prognosis and a particular therapeutic approach (18,20,34,44).

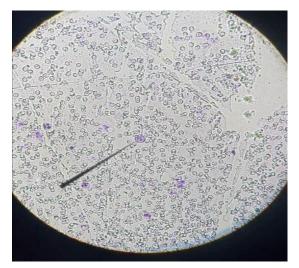

Figure 1. Amastigote phase of cutaneous leishmaniasis by direct smear (Giemsa stain, X100)

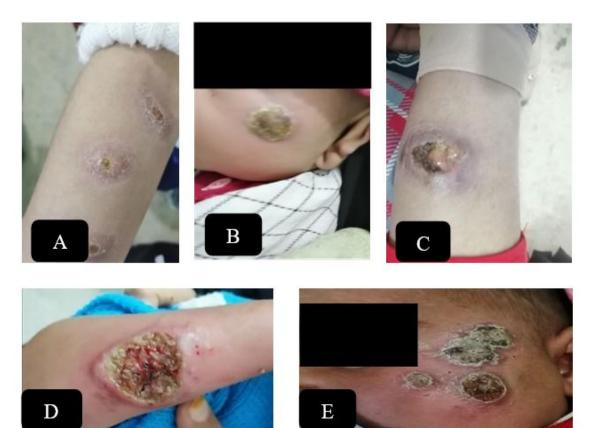

Figure 2. (A, B, C, D & E): Some picture of cutaneous leishmaniasis patients.

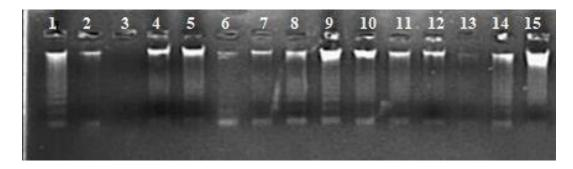

Figure 3. Electrophoreses pattern of DNA extraction of cutaneous leishmaniasis sample, ,1% Agarose ,75 v, 20 mA for 1 hour (10µl in each well). lane (1-10) DNA from tissue sample, (11-15) DNA from pus sample.

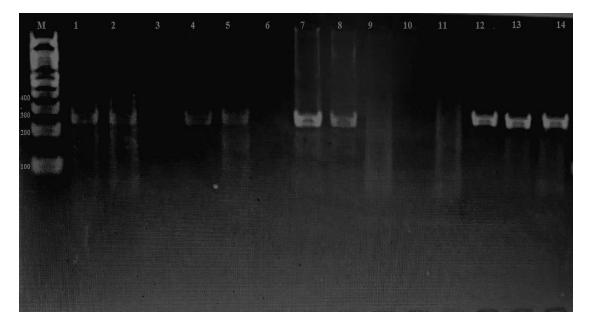

Figure 4. Electrophoresis pattren of Nested-PCR analysis for ITS2 gene: ladder (100-1500.bp), Lane (1-10) leishmanai major and lane (11-14) leishmanai tropica ,PCR product (230) and (215bp) respectively, 1 % Agarose, 75 v, 20 mA for 1 hour (10µl in each well).

Table(2):Detection of Cutaneous Leishmaniasis of all sample by Nested-PCR

Detection	Total	tal Po		e Negative		χ2	P value
method	number	NO.	%	NO.	%		
	of						
	sample						
Nested-PCR	215	178	82.7	37	17.2	92.470	0.000
			%		%		

X2 :represent chi-square value

S:  $P \le 0.05$  Significant

Table 3. Detection cutaneous l	leishmaniasis s	pecies by	Nested-PCR.
--------------------------------	-----------------	-----------	-------------

Species of cutaneous	No.	%	X2	P value	
leishmaniasis					
L.major	37	20.7 %	60.764	0.000	
L.tropica	141	79.2 %			
Total	178	100 %			
X2. Represent chi-square value			$S \cdot P < 0.05$ Significant		

X2: Represent chi-square value S:  $P \le 0.05$  Significant

The bands of DNA that appear in figure (3) and the results of current study showed there are (178) samples of *leishmania*, 37 (20.7%) refer to *L.tropica* with band size 215 bp whereas 141 isolates (79.2%) was *L.major* with band size 230 bp figure (4), that's mean CL foci of *L. major* and *L. tropica* can coexist in the same area, at least in some conditions that remain to be investigated. These results agree with (15,23,40,45), Also the study of (3) confirm that *L.major* was endemic in Jask country more than the *leishmania* species and consider the

zoonotic or rural cutaneous lieshmaniasis. And the study for (46) in Qom province found the PCR results confirmed the parasite causes cutaneous leishmaniasis was *L.major*.

## 4. CONCLUSIONS:

The positive sample of the genetic study was (82.7 %) compared to the microscopically examined samples (60.6 %). After that, the results from the positive samples were used in the Nested-PCR technique by adding another primer to the polymerase chain reaction product to identify the different types of *Leishmania*. The results of the genetic examinations showed that the species *Leishmania major* is the most dominant, at (79.1 %)compared to the type of *Leishmania tropica* at (20.7%).

We conclude from this study that the diagnosis using the polymerase chain reaction (PCR) is more accurate and specialized than the microscopic method in detecting the different types of *Leishmania* parasite and this dangerous parasite is still spreading widely if we compare our results with those of neighboring countries.

## Conflict of Interest

The authors declare that there was no conflict of interest in the present research project.

Ethical approval

Ethical approval is taken from the Department of Life Sciences at the Faculty of Science, University of Babylon, as well as the Babylon Health Department.

## Source of funding

Source of funding / All research costs and funding was subjective.

## 5. REFERENCES

- [1] Reithinger R, Dujardin J-C. Molecular diagnosis of leishmaniasis: current status and future applications. J Clin Microbiol. 2007;45(1):21–5.
- [2] Alemayehu B, Alemayehu M. Leishmaniasis: a review on parasite, vector and reservoir host. Heal Sci J. 2017;11(4):1.
- [3] Azizi K, Soltani A, Alipour H. Molecular detection of Leishmania isolated from cutaneous leishmaniasis patients in Jask County, Hormozgan Province, Southern Iran, 2008. Asian Pac J Trop Med. 2012;5(7):514–7.
- [4] Alhusseini LB, Maleki A, Kouhsari E, Ghafourian S, Mahmoudi M, Al Marjani MF. Evaluation of type II toxin-antitoxin systems, antibiotic resistance, and biofilm production in clinical MDR Pseudomonas aeruginosa isolates in Iraq. Vol. 17, Gene Reports. 2019.
- [5] Alvar J, Canavate C, Gutierrez-Solar B, Jimenez M, Laguna F, Lopez-Velez R, et al. Leishmania and human immunodeficiency virus coinfection: the first 10 years. Clin Microbiol Rev. 1997;10(2):298–319.
- [6] Khazaei S, Hafshejani AM, Saatchi M, Salehiniya H, Nematollahi S. Epidemiological aspects of cutaneous leishmaniasis in Iran. Arch Clin Infect Dis. 2015;10(3).
- [7] Leishmaniasis WHO. Fact sheet No. 375. World Heal Organ Updat Sept. 2016;
- [8] Al-Khafaji ZS, Falah MW. Applications of high density concrete in preventing the impact of radiation on human health. J Adv Res Dyn Control Syst. 2020;12(1 Special Issue).
- [9] Al-Zubaidy B, Radhi NS, Al-Khafaji ZS. Study the effect of thermal impact on the modelling of (titanium-titania) functionally graded materials by using finite element analysis. Int J Mech Eng Technol. 2019;(1).

- [10] Ross R. Note on the bodies recently described by Leishman and Donovan. Br Med J. 1903;2(2237):1261. Ashford RW, Bates PA. Leishmaniasis in the old world. Topley Wilson's Microbiol Microb Infect Collier L, Balows A, M Susman M, Ed. 1998;5.
- [11] Al-khafaji ZS, Radhi NS, Mohson SA. Preparation and modelling of composite materials (polyester-alumina) as implant in human body. Int J Mech Eng Technol. 2018;9(4).
- [12] Dawood NM, Radhi NS, Al-khafaji ZS. Investigation Corrosion and Wear Behavior of Nickel-Nano Silicon Carbide on Stainless Steel 316L. 2020;1002:33–43.
- [13] Al-Warid HS, Al-Saqur IM, Al-Tuwaijari SB, Zadawi KAMAL. The distribution of cutaneous leishmaniasis in Iraq: demographic and climate aspects. Asian Biomed. 2017;11(3):255–60.
- [14] Alavinia SM, Arzamani K, Reihani MH, Jafari J. Some epidemiological aspects of cutaneous leishmaniasis in Northern Khorasan Province, Iran. Iran J Arthropod Borne Dis. 2009;3(2):50.
- [15] Adler S, Theodor O. The behaviour of cultures of Leishmania sp. in Phlebotomus papatasii. Ann Trop Med Parasitol. 1927;21(2):111–34.
- [16] Al-Obaidi MJ, Abd Al-Hussein MY, Al-Saqur IM. Survey study on the prevalence of cutaneous leishmaniasis in Iraqi J Sci. 2016;57(3C):2181–7.
- [17] Bates PA. Transmission of Leishmania metacyclic promastigotes by phlebotomine sand flies. Int J Parasitol. 2007;37(10):1097–106.
- [18] Radhi NS. Preparation, Characterization, and Modeling Functionally Graded Materials in Bio-application. PhD thesis. University of Technology. Iraq; 2015.
- [19] Berman J. Recent developments in leishmaniasis: epidemiology, diagnosis, and treatment. Curr Infect Dis Rep. 2005;7(1):33–8.
- [20] Control C for D. Health information for international travel. US Department of Health and Human Services; 1974.
- [21] Al-Marri S, AlQuzweeni SS, Hashim KS, AlKhaddar R, Kot P, AlKizwini RS, et al. Ultrasonic-Electrocoagulation method for nitrate removal from water. In: IOP Conference Series: Materials Science and Engineering. IOP Publishing; 2020. p. 12073.
- [22] AlSamarai AM, AlObaidi HS. Cutaneous leishmaniasis in Iraq. J Infect Dev Ctries. 2009;3(02):123–9.
- [23] Radhi NS, Al-Khafaji Z. Investigation biomedical corrosion of implant alloys in physiological environment. Int J Mech Prod Eng Res Dev. 2018;8(4).
- [24] von Stebut E, Tenzer S. Cutaneous leishmaniasis: Distinct functions of dendritic cells and macrophages in the interaction of the host immune system with Leishmania major. Int J Med Microbiol. 2018;308(1):206–14.
- [25] Cruz I, Nieto J, Moreno J, Cañavate C, Desjeux P, Alvar J. Leishmania/HIV coinfections in the second decade. 2006;
- [26] Al-Jawabreh A, Schnur LF, Nasereddin A, Schwenkenbecher JM, Abdeen Z, Barghuthy F, et al. The recent emergence of Leishmania tropica in Jericho (A'riha) and its environs, a classical focus of L. major. Trop Med Int Heal. 2004;9(7):812–6.
- [27] Manna L, Reale S, Vitale F, Gravino AE. Evidence for a relationship between Leishmania load and clinical manifestations. Res Vet Sci. 2009;87(1):76–8.
- [28] Al-Mutairi N, Alshiltawy M, Khalawany M El, Joshi A, Eassa BI, Manchanda Y, et al. Treatment of Old World cutaneous leishmaniasis with dapsone, itraconazole, cryotherapy, and imiquimod, alone and in combination. Int J Dermatol. 2009;48(8):862–9.
- [29] Ribeiro-Gomes F, Sacks D. The influence of early neutrophil-Leishmania interactions on the host immune response to infection. Front Cell Infect Microbiol. 2012;2:59.
- [30] Hallé M, Gomez MA, Stuible M, Shimizu H, McMaster WR, Olivier M, et al. The

Leishmania surface protease GP63 cleaves multiple intracellular proteins and actively participates in p38 mitogen-activated protein kinase inactivation. J Biol Chem. 2009;284(11):6893–908.

- [31] David C V, Craft N. Cutaneous and mucocutaneous leishmaniasis. Dermatol Ther. 2009;22(6):491–502.
- [32] Troncarelli MZ, Camargo JB, Machado JG, Lucheis SB, Langoni H. Leishmania spp. and/or Trypanosoma cruzi diagnosis in dogs from endemic and nonendemic areas for canine visceral leishmaniasis. Vet Parasitol. 2009;164(2–4):118–23.
- [33] Romero GA, Guerra M V, Paes MG, Macedo VO. Comparison of cutaneous leishmaniasis due to Leishmania (Viannia) braziliensis and L.(V.) guyanensis in Brazil: therapeutic response to meglumine antimoniate. Am J Trop Med Hyg. 2001;65(5):456– 65.
- [34] Aransay AM, Scoulica E, Tselentis Y. Detection and identification of Leishmania DNA within naturally infected sand flies by seminested PCR on minicircle kinetoplastic DNA. Appl Environ Microbiol. 2000;66(5):1933–8.
- [35] Cruz I, Millet A, Carrillo E, Chenik M, Salotra P, Verma S, et al. An approach for interlaboratory comparison of conventional and real-time PCR assays for diagnosis of human leishmaniasis. Exp Parasitol. 2013;134(3):281–9.
- [36] Odiwuor SOC, Saad AA, de Doncker S, Maes I, Laurent T, El Safi S, et al. Universal PCR assays for the differential detection of all Old World species. 2010;
- [37] Satow MM, Yamashiro-Kanashiro EH, Rocha MC, Oyafuso LK, Soler RC, Cotrim PC, et al. Applicability of kDNA-PCR for routine diagnosis of American tegumentary leishmaniasis in a tertiary reference hospital. Rev Inst Med Trop Sao Paulo. 2013;55(6):393–9.
- [38] Tsukayama P, Núñez JH, De Los Santos M, Soberón V, Lucas CM, Matlashewski G, et al. A FRET-based real-time PCR assay to identify the main causal agents of New World tegumentary leishmaniasis. PLoS Negl Trop Dis. 2013;7(1):e1956.
- [39] Yaghoobi-Ershadi MR, Shahbazi F, Darvishi M, Akhavan AA, Jafari R, Khajeian M, et al. Molecular epidemiological study of cutaneous leishmaniasis in the focus of Bushehr city, southwestern Iran. J Arthropod Borne Dis. 2013;7(2):113.
- [40] Nabaa S. Radhi et al. Nabaa S. Radhi et al., Investigation Biomedical Corrosion of Implant Alloys in Physiological Environment. Int J Mech Prod Eng Res Dev [Internet]. 2018;8(4):247–56. Available from: http://dx.doi.org/10.24247/ijmperdaug2 Rodriguez-Cabezas MN, Mesa-Valle CM, Azzouz S, Moraleda-Lindez V, Craciunescu D, Gutierrez-Rios MT, et al. In vitro and in vivo activity of new rhodium (III) complexes against Leishmania donovani. Pharmacology. 2001;63(2):112–9.
- [41] AL-Hucheimi S. A comportive study of some methods used for cutaneous leishmaniasis. MSc. Thesis, AL-Kufa Univ; 2005.
- [42] Abdulraheem FS, Al-Khafaji ZS, Hashim KS, Muradov M, Kot P, Shubbar AA. Natural filtration unit for removal of heavy metals from water. In: IOP Conference Series: Materials Science and Engineering. IOP Publishing; 2020. p. 12034.
- [43] Ali L, Al-Hadraawy SK. Detection of cutaneous leishmaniasis species using nested polymerase chain reaction (nested-PCR) technique and phylogenetic tree in Al-Najaf province/Iraq. Drug Invent Today. 2019;11(8).
- [44] Veysi A, Vatandoost H, Arandian MH, Jafari R, Yaghoobi-Ershadi MR, Rassi Y, et al. Laboratory evaluation of a rodenticide-insecticide, coumavec®, against Rhombomys opimus, the main reservoir host of zoonotic cutaneouse leishmaniasis in Iran. J Arthropod Borne Dis. 2013;7(2):188.