First Implantation Of Biventricular Pacemaker - Cardiac Resynchronization Therapy

P.I. Zakharov¹, A.I.Protopopova², N.M.Gogolev³, S.V. Lomonosov⁴, S.V. Sivtsev⁵, A.S. Korostelev.⁶

Abstract: North-Eastern Federal University, NEFU, GAU RS (Y) «Republican Hospital № 1 – National Center of Medicine», Yakutsk, Russian Federation

The article presents the first successful experience of electrophysiological treatment of CHF by the method of implantation of a biventricular pacemaker (ECS) of cardiac resynchronization therapy (CRT) in the Republic of Sakha (Yakutia). A clinical case, surgical technique of CRT implantation are described. A brief overview of this treatment method to date.

Keywords: pacemaker, cardiac resynchronization therapy, first experience, Yakutia

1. INTRODUCTION

Chronic heart failure of various etiologies is one of the most common pathologies among the adult population of developed countries. Its prevalence in the world is quite high (about 22 million patients), especially in the Russian Federation (it occurs in 7% of the population - about 7.9 million patients) [1, 2]. In North America and Europe, approximately 2.5% of adults have CHF. Thus, the treatment of CHF is one of the main tasks of public health in all economically developed countries.

Undoubtedly, the first publications on the dependence of the pumping function of the heart on the sequence and synchronicity of conduction of excitation through the atria and ventricles of the heart date back to the beginning of the 20th century. The very first work is the article of C. Wiggers, a famous American physiologist, dated 1925, in which the author reports on the non-physiological nature of stimulation of the apex of the right ventricle in mammals [5]. As a result, with the development of cardiology, several papers have been published on the alternative position of the right ventricular electrode in terms of the extension of excitation to myocardial contractility and cardiachemoedynamics[6-9].Subsequently, the simplicity and safety of endocardial implantation of the electrode in the apex position of the right ventricle led to the fact that for a long period of time this technique, in fact, had no alternative, and the problem of its non-physiological nature faded into the background.Until the end of the 1980s, bundle branch blocks were not considered as factors affecting intracardiac hemodynamics, the pathogenesis of CHF and the life expectancy of patients. The development of echocardiography and widespread use made it possible to pay attention to cardiohemodynamic disorders in the presence of a wide QRS complex and especially in left bundle branch block (LBBB).In any case, the fundamental work on this issue was published by C.L. Grines et al. (1989) [10]. Thus, the main prerequisite for the emergence and development of CRT was the understanding of the negative consequences of dyssynchrony.

Most authors admit that the first publication on CPT was the article by S. Cazeau et al. in 1994 The authors described a clinical case of using four-chamber continuous cardiac pacing in a patient with end-stage heart failure, NYHA FC IV, left bundle branch block with a QRS duration of more than 200 ms, and degree I atrioventricular block [3] The patient was implanted with a DDD pacemaker with endocardial electrodes in the right heart, coronary sinus and thoracoscopically implanted with an epicardial electrode to stimulate the left ventricle. As a result of resynchronizing stimulation at the hospital stage, an increase in the ejection fraction (EF) of the left ventricle (LV) by 20–25% was noted, and the patient's condition began to correspond to FC II according to NYHA. J.C. Daubert et al. (1998) proposed to pass an electrode for LV stimulation through coronary veins [4]. This implantation technique is most widespread, and the manufacturing companies have created special electrodes and systems for delivering the electrode to the venous system of the heart.

The history of the development of electrophysiological methods of treatment in Yakutia began back in 1988, the first such operation was the implantation of a single-chamber pacemaker (ECS), on the basis of the Republican Hospital. In 2004, the first operations on the implantation of a two-chamber pacemaker were also performed. At present, once mastered operations have become routine, standard operations, which are currently being carried out up to two and a half hundred per year. On the 26 June 2019 in the Republic of Sakha (Yakutia), a new stage of development began, a relatively new method of electrophysiological surgical treatment of CHF was performed, the implantation of a three-chamber pacemaker of cardiac resynchronization therapy. A positive result of treatment was obtained, according to the instrumental studies carried out after 3 months after the operation.

So, the purpose of our article was to write about performing of the first in the Republic of Sakha (Yakutia) implantation of biventricular pacemaker of cardiac resynchronization therapy. The operation was performed at the Republican Hospital No. 1 - National Center of Medicine in June 26, 2019.

2. CLINICAL OBSERVATION

Patient S., 62 years old, was observed in the Republican Cardiological Dispensary "RH # 1-National Center of Medicine" with complaints of shortness of breath with moderate physical exertion, pain in the heart, decreased exercise tolerance, periodically general weakness, dizziness.

From the anamnesis it is known that on 12/08/2016 he had a Q-positive MI of the anteroposterior LV region. According to emergency indications, SCAG was performed from 08.12.2016 with further TBCA with stenting d / 3, s / 3 OA LCA DES-stent Merlbiomime 4.0x24, TBCA VTK2 dated 08.12.16. TBCA with stenting p / s DV1 from 24.12.16. LAD stenosis in the proximal segment 50-70%, distal LAD stenosis 80%. Critical stenosis of the

European Journal of Molecular & Clinical Medicine ISSN 2515-8260 Volume 07, Issue 10, 2020

mouth of the VTK1.Since 2017, he has noted the appearance of shortness of breath and periodic pressing pain in the heart area with moderate physical exertion. He was examined at the Republican Cardiological Dispensary - according to the results of HMECG, a violation of the heart rhythm in the form of AV blockade was revealed, there were no indications for implantation of a pacemaker. Conservative therapy with follow-up was recommended. In 2018, according to echocardiography, a decrease in the pumping function of the heart, EF-52%, the appearance of hypokinesis of the basal, antero-septal, mid-anterior-septal, apical and lateral segments, confirmed by an ECG with a complete blockade of LPH.Insufficiency of 1 degreeMK, 1 degreeTC were observed. In 2019, the survey showed negative dynamics. According to the results of echocardiography, end-diastolic size 5.7 cm, end-systolic size 4.3 cm, end-diastolic volume 131 ml, end-systolic volume 76 ml, ejection fraction (according to Teichholz - 49%, Simpson's formula - 42%), hypokinesis of the mid-anterior septal, lateral and posterior segments of the LV. Lack of AK, MK and 1degree.TC 1 degree pulmonary hypertension. ECG showed sinus bradycardia with a heart rate of 50 per minute, complete blockade of the left bundle branch with a wide ventricular complex, QRS-168 msec, EOS to the left was revealed.

Complete examination showed progression of heart failure, diagnosis I42.8.Ischemic cardiomyopathy. I25.2 ischemic heart disease. Angina pectoris 2 FC. PEAKS (Q positive MI, anterior disseminated from 08.12.2016). Coronary sclerosis. TBCA with stenting OA LCA, TBCA VTK2 from 08.12.16. TBKA with stenting DV1 were made on 24.12.16. I44.7 LDC: Complete blockade of LBG. Transient AV block of the 2nd degree. Ryan grade 5 ventricular premature beats. I35.1 1 degree Insufficiency of AC,1 degree, MC1 degree TC. Background: I11 Hypertensive disease of stage 3, achieved degree of AH 2, risk of CVC 4.Taking into account the progression of heart failure, on the basis of the instrumental studies and anamnesis, the patient was offered the operation of implantation of a pacemaker cardiac resynchronization therapy. The patient's consent was obtained.

On 26.06.2019, the operation of implantation of the pacemaker of cardiac resynchronization therapy was performed.

Pacemaker implantation of cardiac resynchronization therapy is a continuation of the operation of implantation of a two-chamber pacemaker. After appropriate preparation of the patient, antibiotic prophylaxis, treatment of the surgical site and adequate local anesthesia, an incision was made in the left pectoral region, followed by the creation of a subcutaneous pacemaker bed. Using the Seldinger technique, the subclavian vein was cannulated in three separate sites, one for each pacemaker electrode: the right atrium (RP), right ventricle (RV), and left ventricle (LV).Then the RV electrode is directed through the tricuspid valve and positioned in the interventricular septum of the RV and screwed into the myocardium, the right atrial electrode is installed in the appendage of the RV and also screwed in. After receiving the acceptable parameters from the electrodes (impedance, stimulation threshold and sensitivity), the next stage of the operation, the transition to the positioning of the LV electrode. Photo $N_{\rm D}1$.

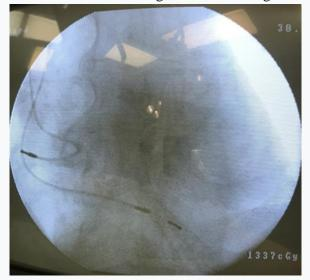

Photo №1 Electrodes in the right atrium and right ventricle

The guide catheter is inserted through the introducer into the PN cavity and the catheter tip is inserted into the orifice of the coronary sinus. A catheter with a balloon for obturation of the CS was passed through the guide catheter into the coronary sinus. Next, the balloon and coronary sinus were filled with a contrast agent. The inflated balloon prevents the contrast medium from returning to the atrium, which allows the necessary contrasting of the coronary veins. Based on the images obtained, a large vein of the heart was selected, the LV electrode was positioned in a large vein of the heart using a guiding catheter. Stimulation threshold 1.0 B, at the time of trial LV stimulation, there is a twitching of the diaphragm muscles. Taking into account the effect on the diaphragmatic muscles, the LV electrode is positioned in the posterior vein of the left ventricle according to the method described above. The stimulation threshold is 0.5 V; during trial stimulation, the LV lateral wall is excited. After removal of the catheter, the LV electrode is guided into the posterior LV vein using a guide catheter. During control measurements of parameters from the LV, adequate parameters of the stimulation threshold, sensitivity and resistance were obtained. After connecting the resynchronization therapy stimulator, a synchronous contraction of the RV and LV is determined.

Most of the electrodes with passive fixation available in the arsenal of modern medicine are installed in the lateral or posterolateral branches. Most authors agree that the choice of vein for LV electrode implantation is a decisive factor in the outcome of CRT. It is important that the LV electrode is located in the lateral wall of the LV, since in most cases the depolarization wave reaches this part of the myocardium later [11]. Photo No2.

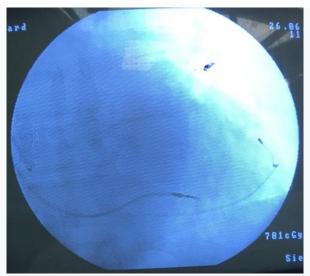

Photo №2. Electrodes in the right heart and left ventricle

The duration of the operation was 2 hours 10 minutes. The patient was transferred from the operating unit to the general ward. The postoperative period was uneventful, the healing of the postoperative wound was by primary intention. The patient was discharged in satisfactory condition on 6-7 days.

Control instrumental studies were carried out at 3,6,9 months after the operation, the patient's well-being is satisfactory, notes an increase in exercise tolerance, an increase in walking distance, a decrease in shortness of breath during exercise. EchoCG results are presented in Table №1, ECG results are presented in Table №2.

	Before surgery	After surgery	After surgery	After surgery
		(in 3 months)	(in 6 months)	(in 9 months)
End-diastolic	5,9 cm	5,4 cm	5,1 cm	5,3 cm
dimension(EDD)				
End-	4,5 cm	3,9 cm	3,6 cm	3,6 cm
systolicdimension				
(ESD)				
End-	131 ml	97 ml	86 ml	105 ml
diastolicvolume				
(EDV)				
End-	76 ml	44 ml	39 ml	49 ml
systolicvolume				
(ESV)				
LV ejection	49	53	58%	60%
fraction (EF)				
according to the				

Teichholz				
formula%				
LV ejection	42	56	55%	60%
fraction (EF)				
according to				
Simpson's				
formula%				
Violation of LV	Hypokinesis of	No clear zones	Areas of	Hypokinesis of
contractility	the mid-septal,	of hypokinesis	hypokinesis of	the basal and
	antero-septal,	were identified.	the lower LV	middle
	lateral and		segments.	segments of the
	posterior			LV.
	segments			
Otherdata	Insufficiency of	Insufficiency of	Insufficiency of	Insufficiency of
	AV 1 degree,	MV 0-1 degree,	MV 0-1 degree,	MV 0-1 degree,
	MV 1-2 degree,	insufficiency of	insufficiency of	insufficiency of
	TV 1 degree	TV 1 degree	TV 1 degree	TV 1 degree
	LAV 1 degree			
	The estimated			
	pressure in RV			
	is 31 mm Hg			
	in LA 23 mm			
	Hg.			

Table №1 Electrocardiographic (ECG) data before and after surgery

	Beforesurgery	After surgery	After surgery	After surgery
		(in 3	(in 6 months)	(in 9 months)
		months)		
Rhythm	Sinusbradycardiawith	The rhythm	The rhythm of	The rhythm of
	50 bpm	of	P-synchronized	P-
		biventricular	biventricular	synchronized
		stimulation	stimulation	biventricular
		with 55 bpm	with 52 bpm	stimulation
				with 53 bpm
Electrical axis of	To the left	To the left	Closer to	Closer to
the heart			vertical	vertical
Violationofconduct	Complete left His	no	no	no
	bundle branch block			
QRS	168 msec	154 msec	144 msec	144msec
PQ	180msec	154 msec	134 msec	136 msec

European Journal of Molecular & Clinical Medicine ISSN 2515-8260 Volume 07, Issue 10, 2020

ProngP	64 msec	118msec	58 msec	42msec
--------	---------	---------	---------	--------

3. DISCUSSION

Cardiac resynchronization therapy (CRT) is a clinically proven treatment for chronic heart failure (CHF) accompanied by cardiac dyssynchrony. The results of randomized controlled trials have demonstrated a significant improvement in cardiac functions and cardiac efficiency in patients with CHF with severe left ventricular (LV) systolic dysfunction with a decrease in EF of less than 35% and the presence of inter- and intraventricular myocardial dyssynchrony [12,13,14], decreased symptoms , improving the quality of life, increasing life expectancy, reducing the frequency of hospitalizations for CHF, mortality from CHF and overall mortality [15,16,17]. It should be noted that until recently, patients with severe CHF (NYHA (New York Heart Association) III – IV functional class (FC)) and widening of the QRS complex on the surface ECG up to 120 ms or more were referred to CRT.

Also, natural and socio-economic extreme conditions of human life in the North play an important role in the development and aggravation of cardiovascular diseases. Residents of the North are more likely than southerners to suffer not only from colds, but also from cardiovascular diseases (CVD) [18].

During follow-up, in the long-term period after the CRT implantation operation, a positive effect of treatment is observed. Clinical condition, hemodynamic parameters, exercise tolerance are improving. Patients with congestive heart failure, when signs of interventricular dyssynchrony are detected, are promising candidates for CRT.

Based on the foregoing, the development of a new method of treating CHF in the Republic of Sakha (Yakutia) showed that there is a possibility of performing this operation not only in Federal centers. Which, in turn, is more convenient for patients to receive high-quality medical care in the field of cardiovascular surgery in the region of residence.

4. REFERENCE

- [1] Ageev F.T., Belenkov Yu. N., Fomin I.V. Et al. The prevalence of chronic heart failure in the European part of the Russian Federation data from EPOCH-CHF // Heart Failure. 2006. No. 7 (1). P. 111-115.
- [2] Belenkov Yu. N., Fomin I.V, Mareev V. Yu. Et al. The prevalence of chronic heart failure in the European part of the Russian Federation - data from EPOCH-CHF (part 2) // Heart Failure. 2006. No. 7 (3). P. 3-7.CyberLeninka: <u>https://cyberleninka.ru/article/n/retrospektivnyy-analiz-rezultatov-primeneniyahronicheskoy-resinhroniziruyuschey-terapii-u-patsientov-s-serdechnoy</u>
- [3] Cazeau S., Ritter P., Bakdach S. et al. Four chamber pacing in dilated cardiomyopathy // Pacing Clin. Electrophysiol. 1994. V. 17. P. 1974–1979.
- [4] Daubert J.C., Ritter P., Le Breton H. et al. Permanent left ventricular pacing with transvenous leads inserted into the coronary veins // PACE. 1998. V. 21. P. 239–245.

- [5] Wiggers C.J. The muscular reactions of the mammalian ventricles to artificial surface stimuli // Am. J. Physiol. 1925. V. 73. P. 346– 378.
- [6] Vagnini F.J., Gourin A., Antell H.I. et al. Implantation sites of cardiac pacemaker electrodes and myocardial contractility // Ann. Thorac. Surg. 1967. V. 4. P. 431–439. 3
- [7] Tyers G.F. Comparison of the effect on cardiac function of singlesite and simultaneous multiple-site ventricular stimulation after A-V block // J. Thorac. Cardiovasc. Surg. 1970. V. 59. P. 211–217.
- [8] Gibson D.G., Chamberlain D.A., Coltart D.J. et al. Effect of changes in ventricular activation on cardiac haemodynamics in man. Comparison of right ventricular, left ventricular, and simultaneous pacing of both ventricles // Br. Heart J. 1971. V. 33. P. 397–400.
- [9] De Teresa E., Chamoro J.L., Pupon A. An even more physiological pacing: changing the sequence of ventricular activation // Proceedings of the VIIth World Congress on Cardiac Pacing / Ed. by E. Steinbach. Vienna, 1983. P. 95–100.
- [10] Grines C.L., Bashore T.M., Boudoulas H. et al. Functional abnormalities in isolated left bundle branch block; the effect of interventricular asynchrony // Circulation. 1989. V. 79. P. 845–853
- [11] Bockeria, LA Technical aspects of implantation of biventricular devices in patients with congestive heart failure. Optimization of techniques for improving safety and efficiency / L. A. Bockeria, V. A. Bazaev, O. L. Bockeria, V. V. Chumakov // Annals of arrhythmology. 2006. No 1. P. 34–39.
- [12] Danielyan M.O. Prediction and treatment of chronic heart failure (data of 20 years of observation) Text .: Author's abstract. Of. Med.sciencesCand. Dis. M., 2001
- [13] Dimov A.C. Supermortality in Russia as a medical and philosophical problem Text. / A.C. Dimov, N.I. Maximov // Russian Journal of Cardiology. 2011. - No. 1 (87). - P.90-97
- [14] Evaluation of the efficacy of biventricular resynchronizing cardiac stimulation by tissue myocardial Doppler echocardiography Text. / Yu. I. Buziashvili, A. Sh. Revishvili.
- [15] Kuznetsov V.A. Cardiac Resynchronization Therapy: Selected Questions. M .: Abis, 2007.
- [16] High prevalence of left ventricular systolic and diastolic asynchrony in patients with congestive heart failure and normal QRS duration Text. / C.M. Yu, H. Lin, Q. Zhang, J.E. Sanderson // Heart. 2003. - V.89. - P.54-60.
- [17] The effect of cardiac resynchronization on morbidity and mortality in heart failure Text. J.G.F. Cleland, J.C. Daubert, E. Erdmann, N. Freemantle, D. Gras, L. Kappenberger, L. Tavazzi, for the Cardiac.
- [18] Zakharov P.I. Optimization of methods of surgical correction of heart and vascular defects in the Arctic and Subarctic on the example of the Republic of Sakha (Yakutia). Abstract dissertation. Doctor of Medical Sciences, Moscow, 2014; 48 p. Zakharov P.I. Optimizatsiametodovkhirurgicheskoikorrektsiiporokovserdtsaisosudov v usloviakhArktiki I SubarktikinaprimereRespubliki Sakha (Yakutia). [Dissertation], M., 2014; 48.